1-



2-

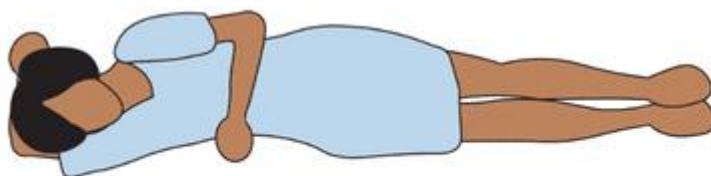

3-

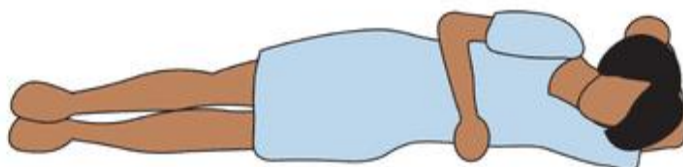

4-



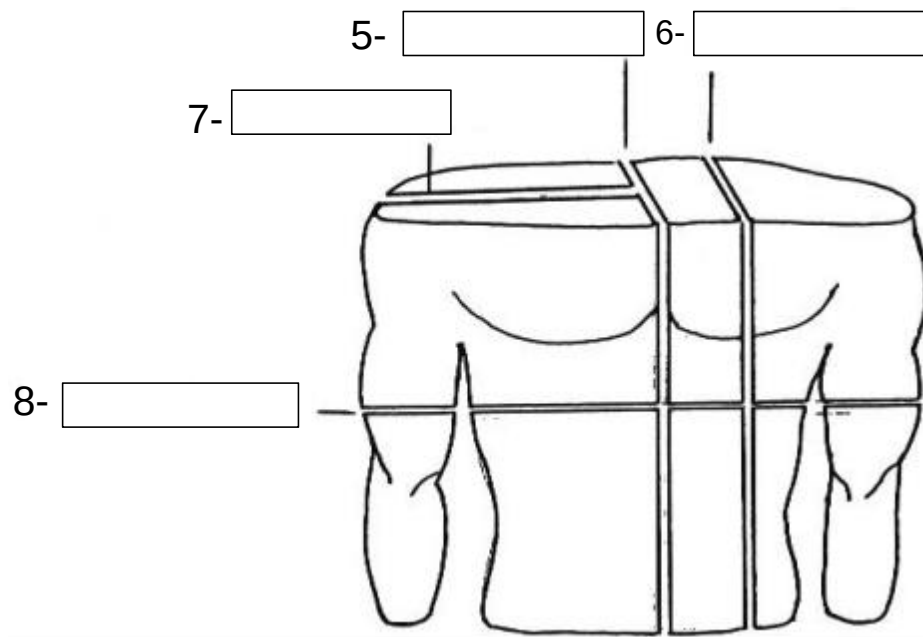

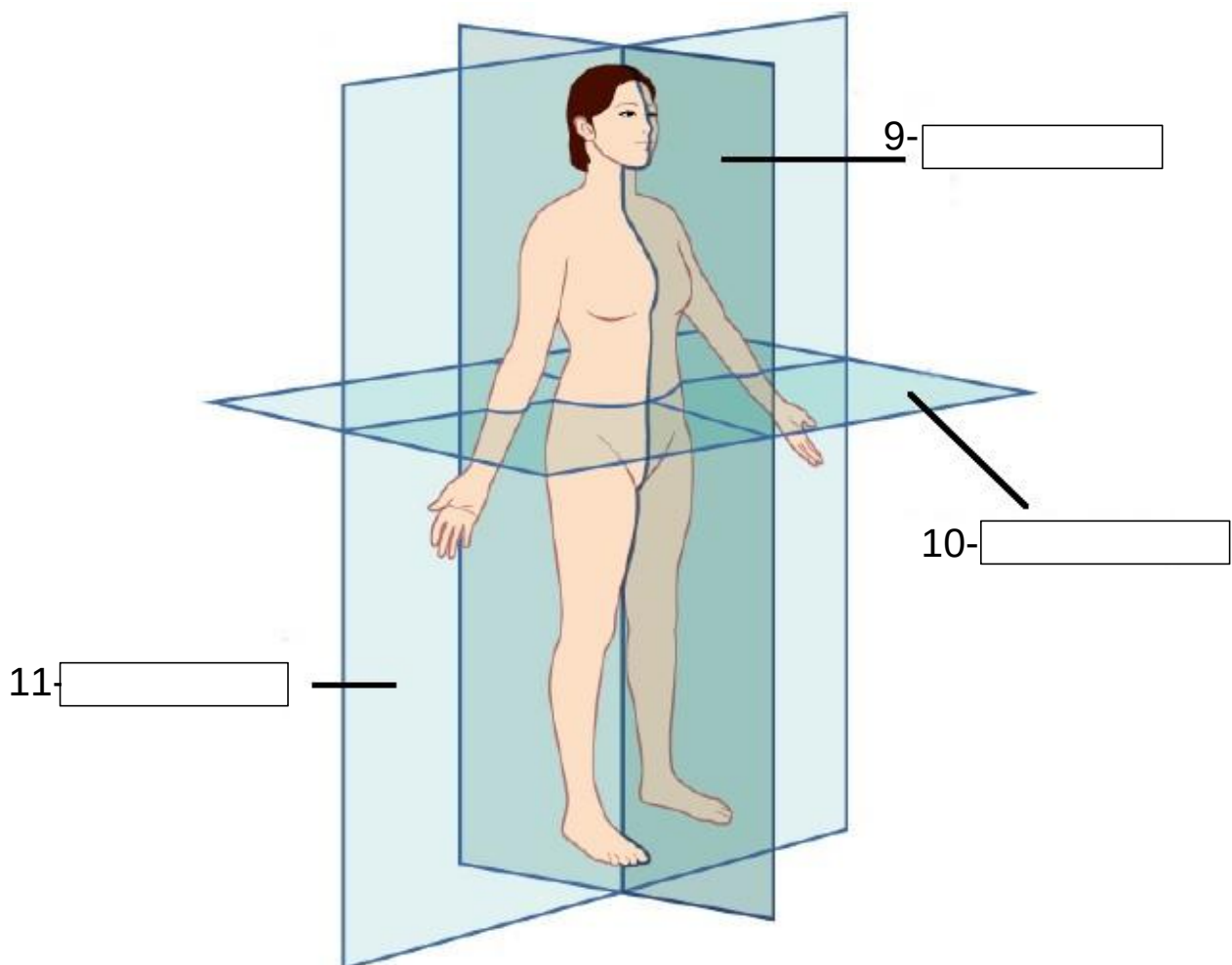

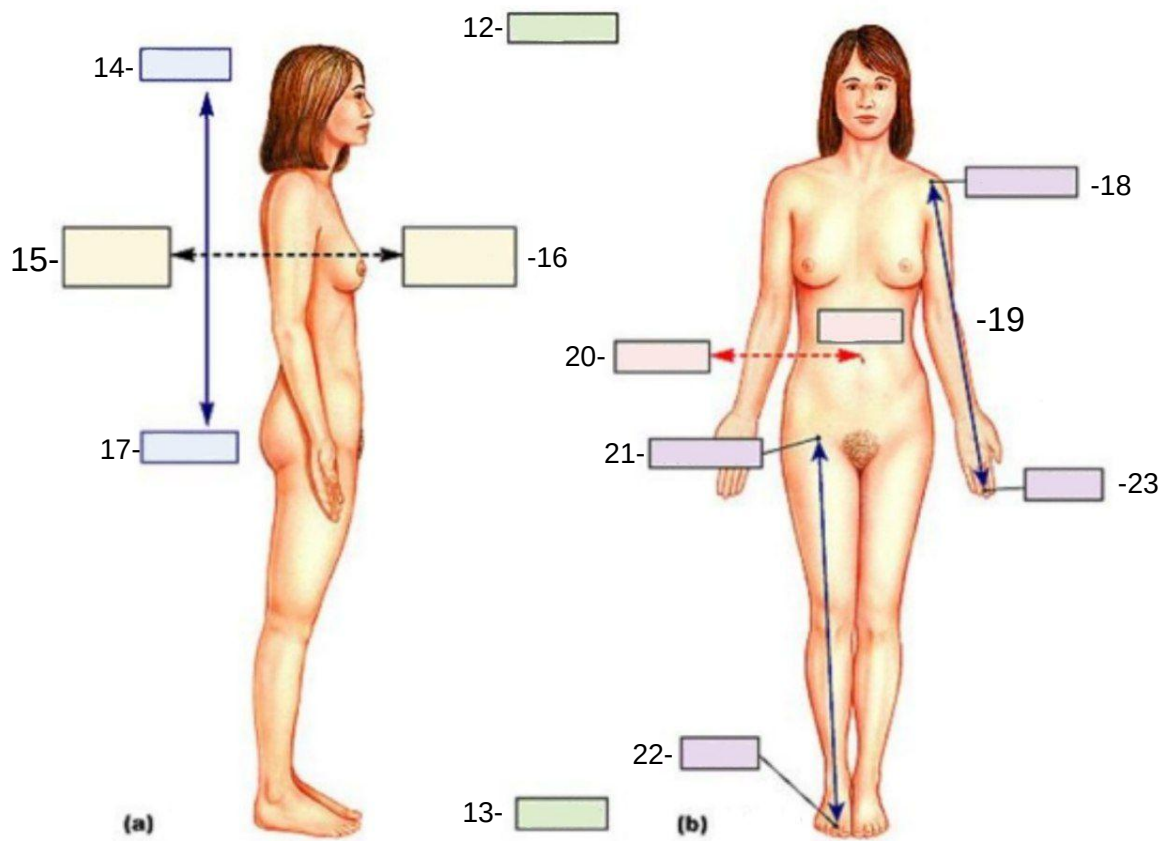

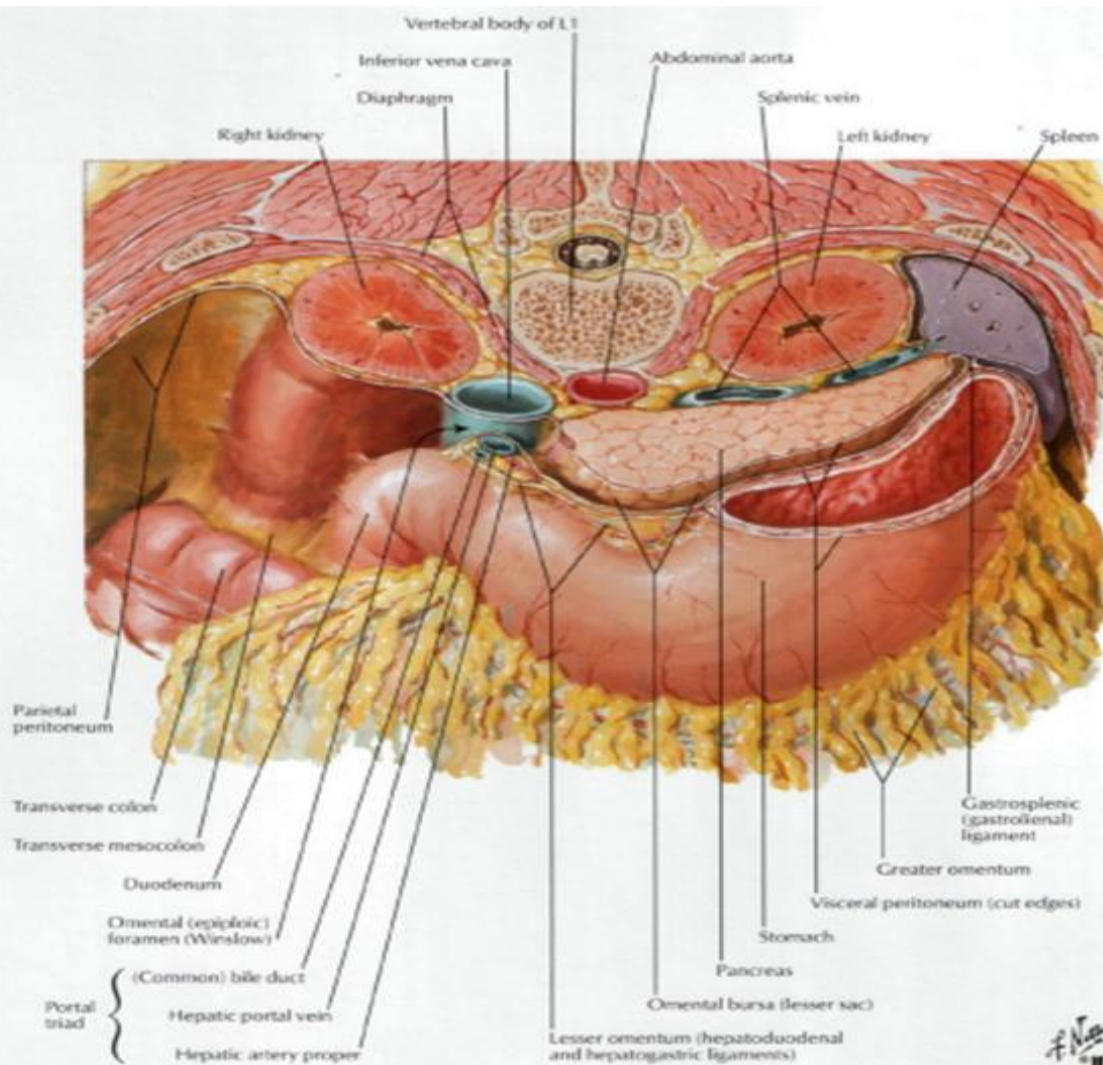

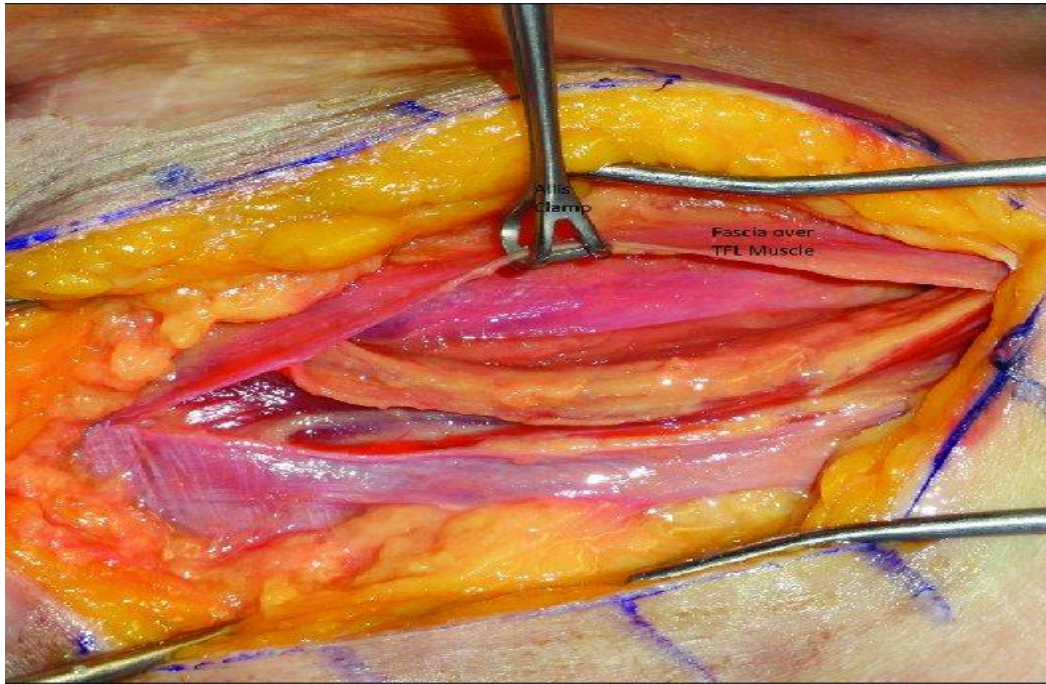

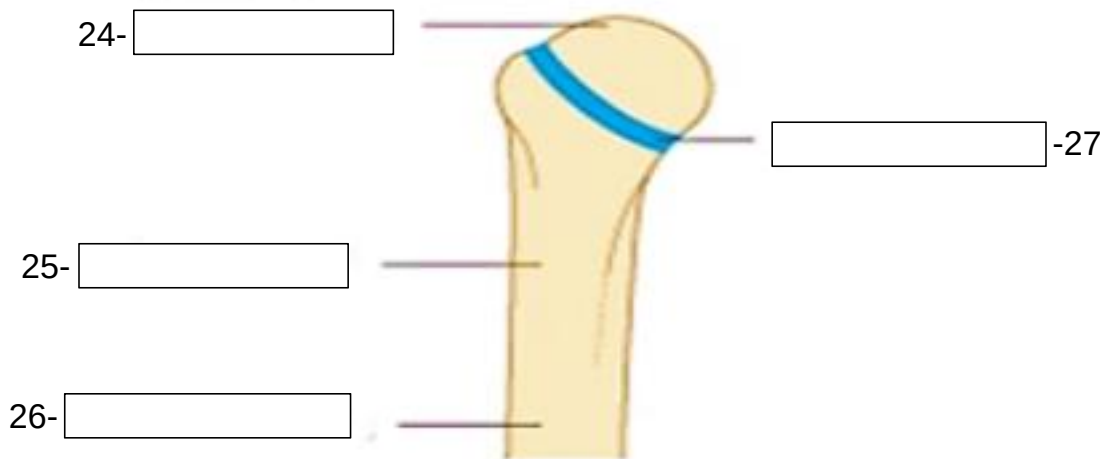

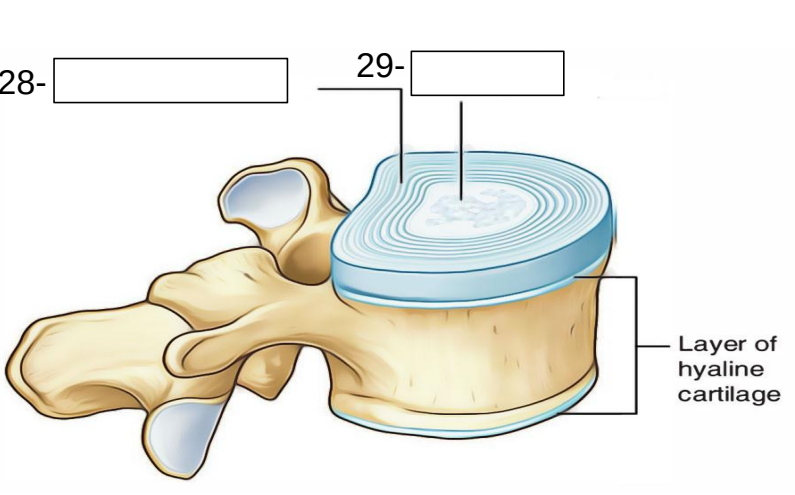

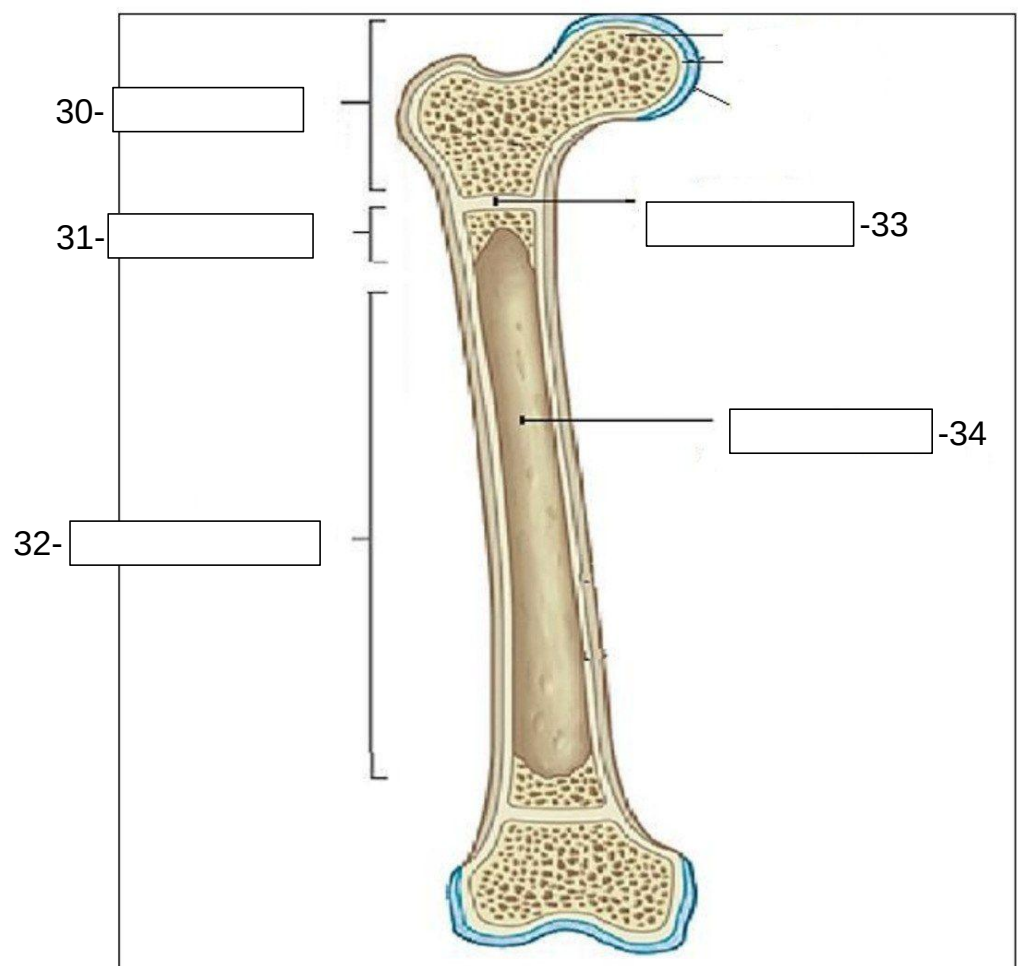

36-



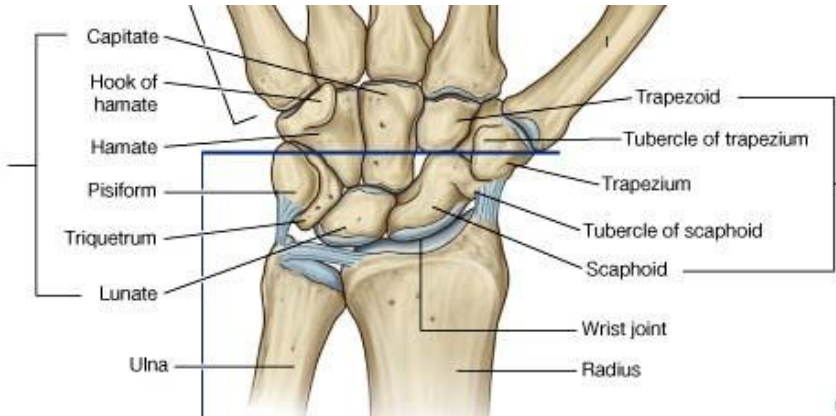

-35

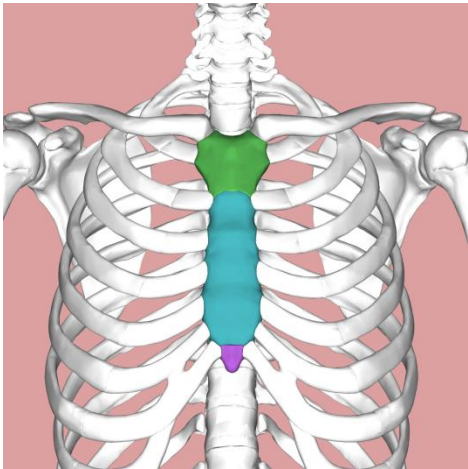

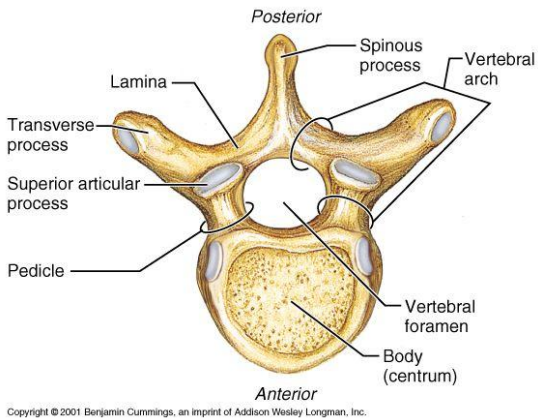

Copyright © 2001 Benjamin Cummings, an imprint of Addison Wesley Longman, Inc.

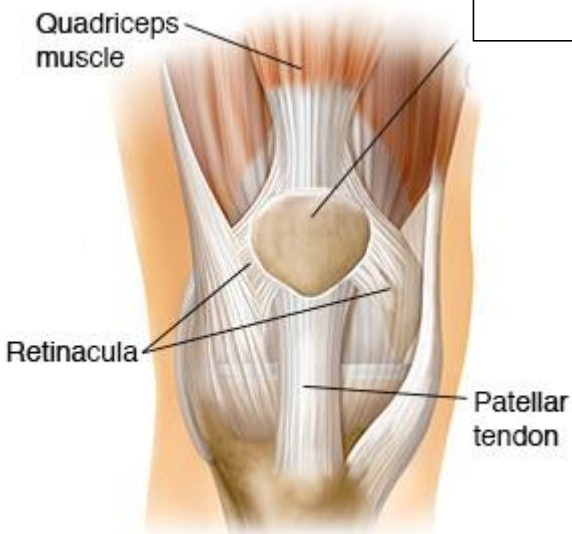

-37



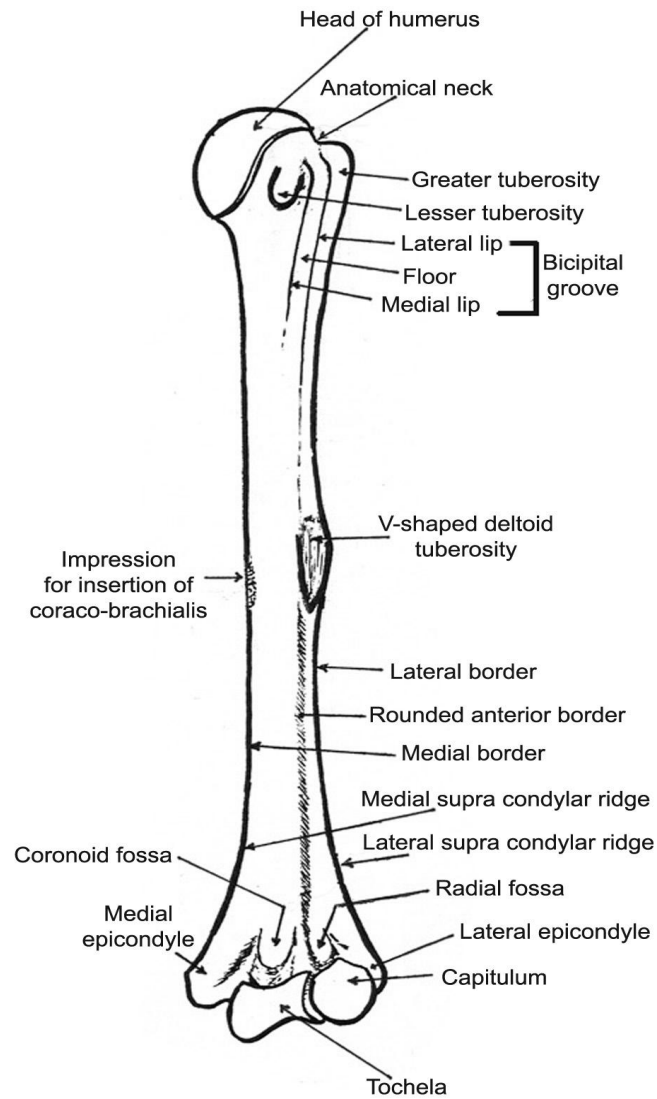

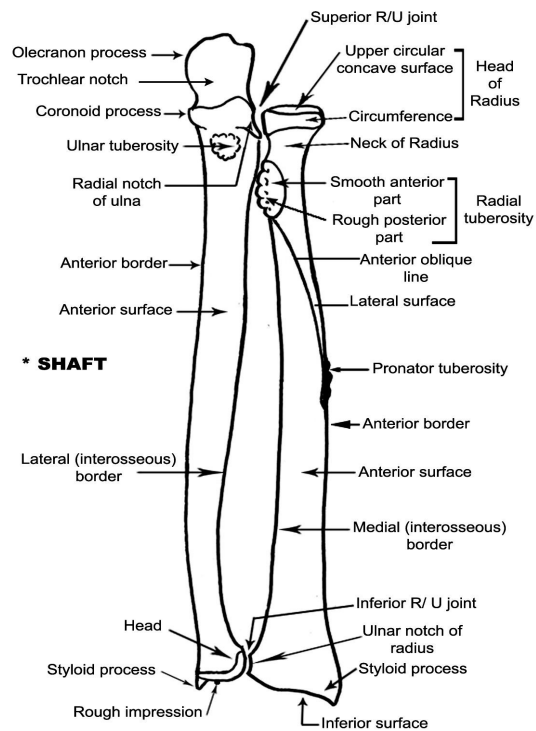

39-

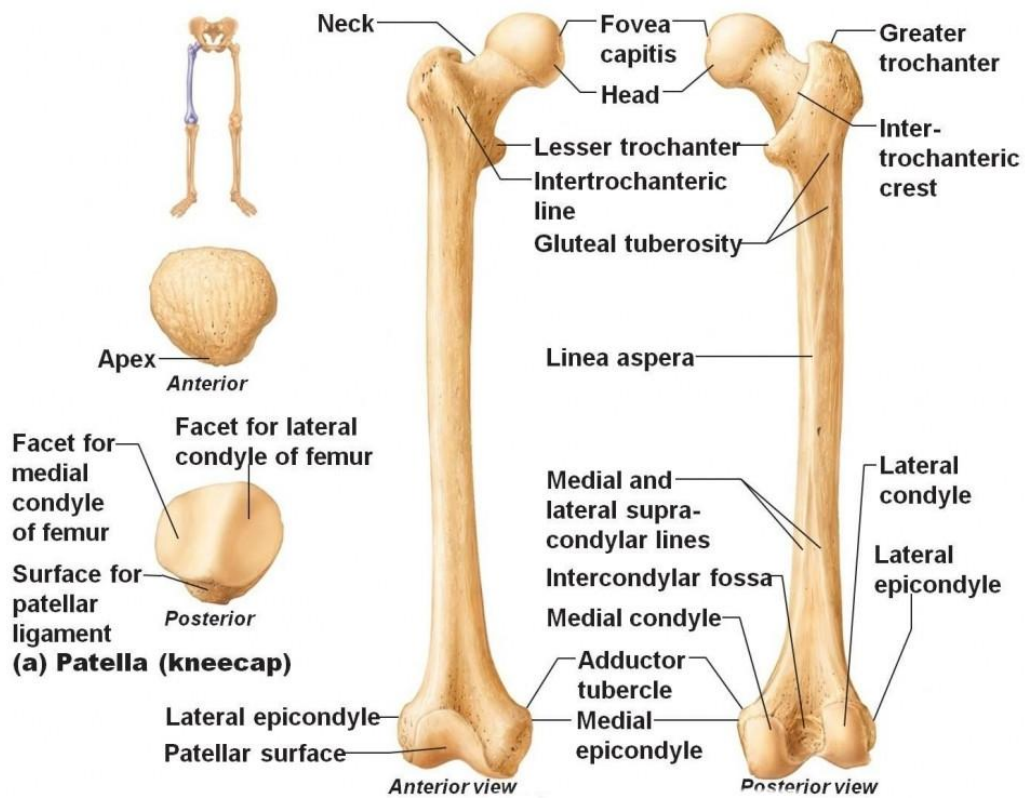

Bones of right leg

Anterior view



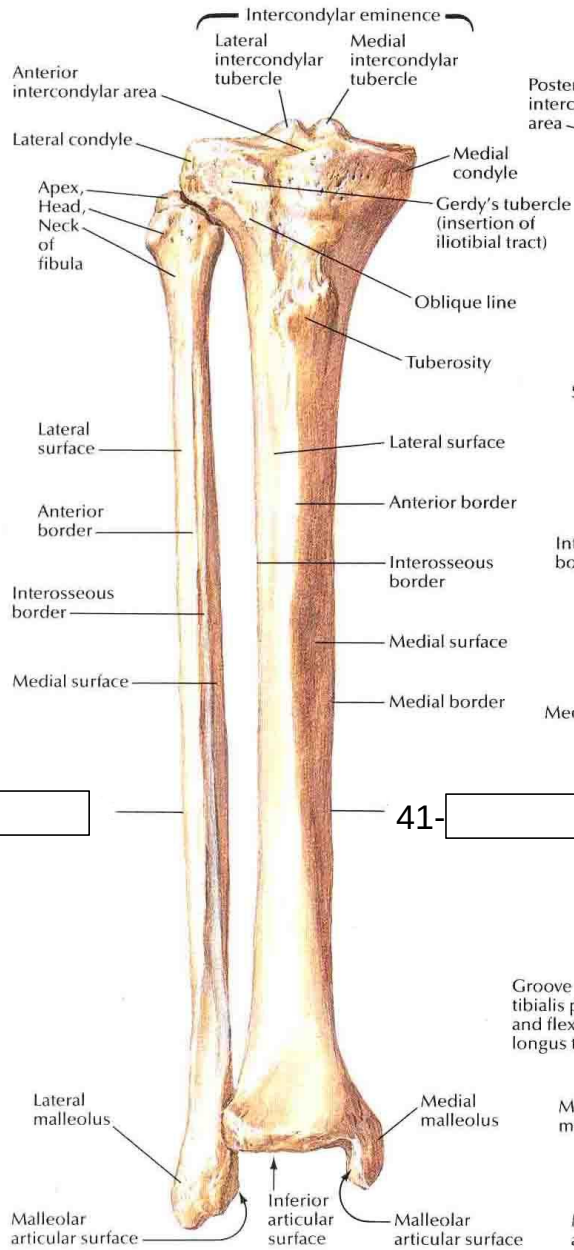

Posterior view



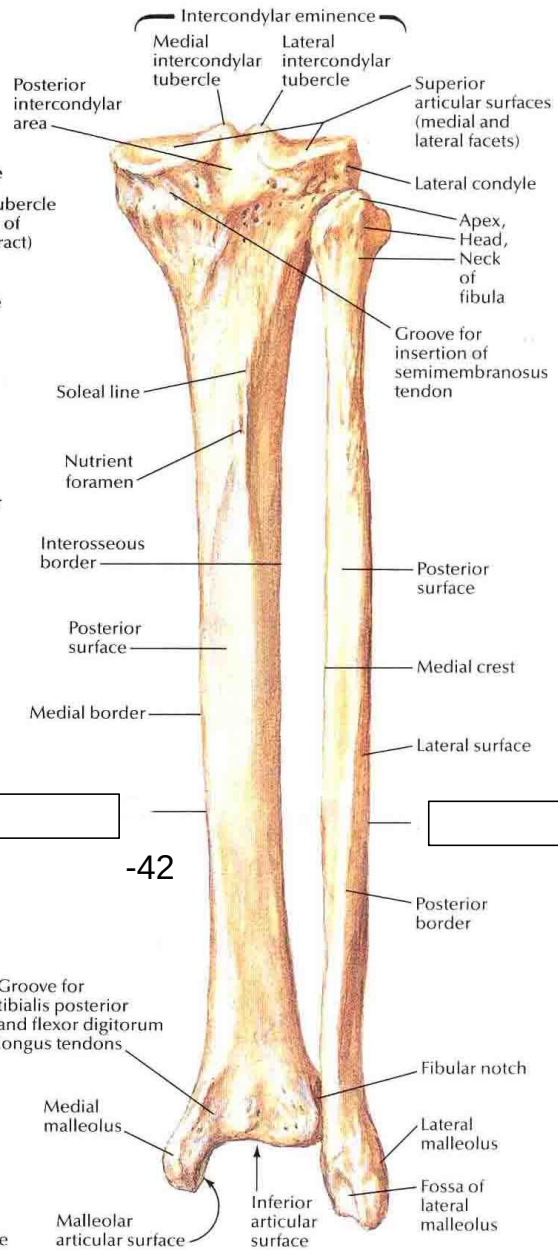

43-

41-



-42

-40

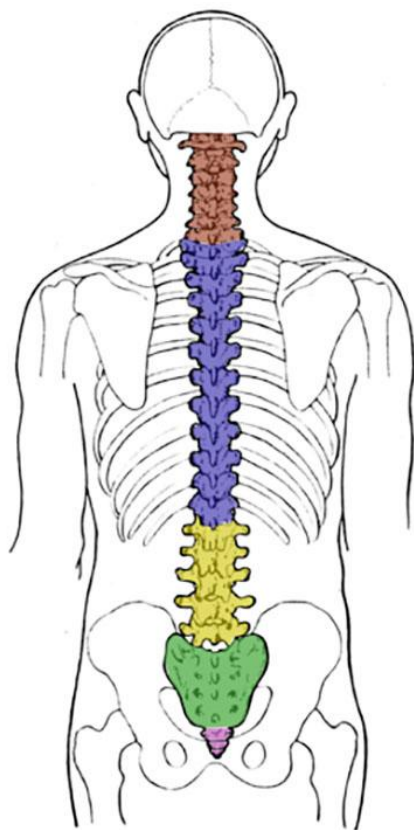

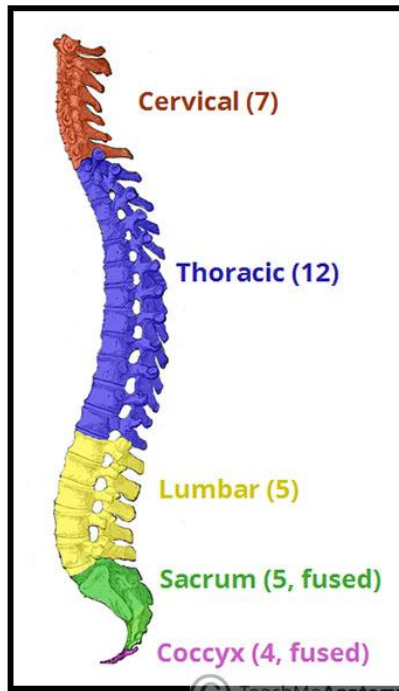

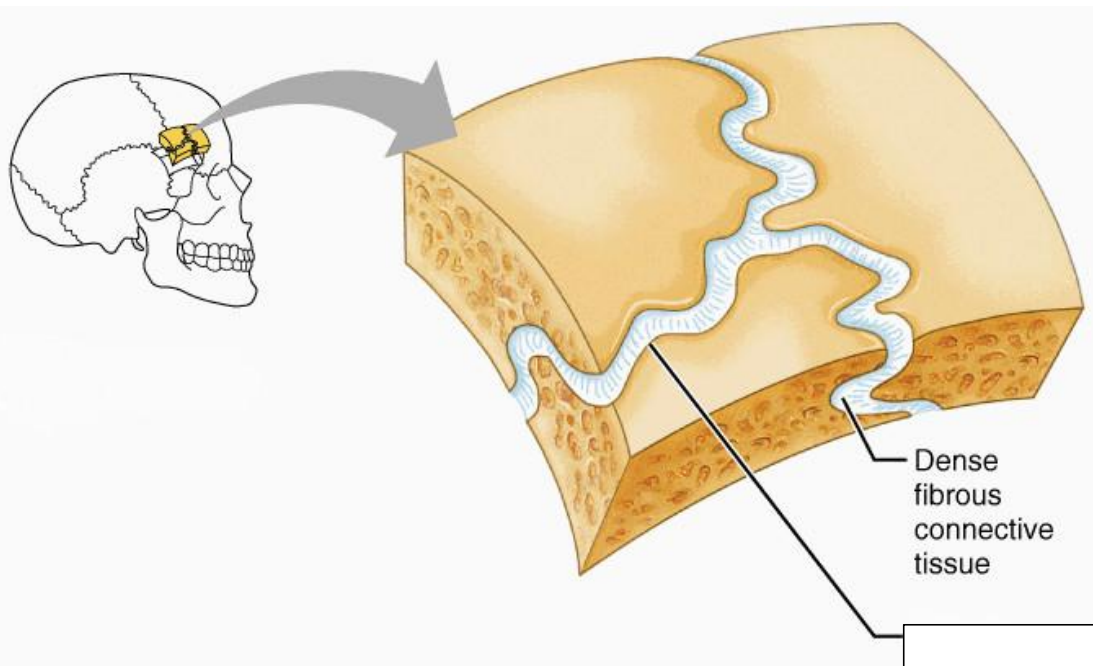

45-



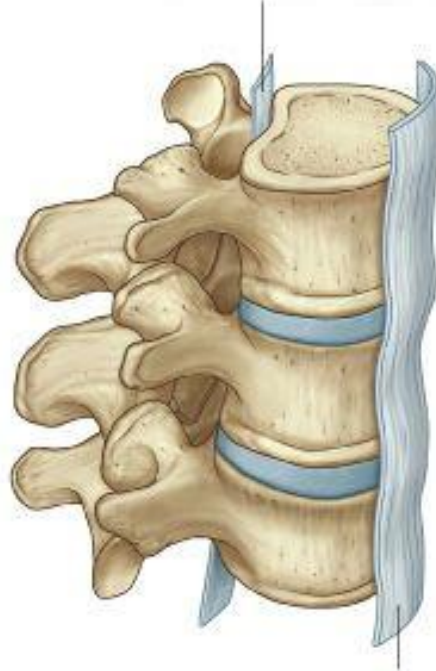

46-



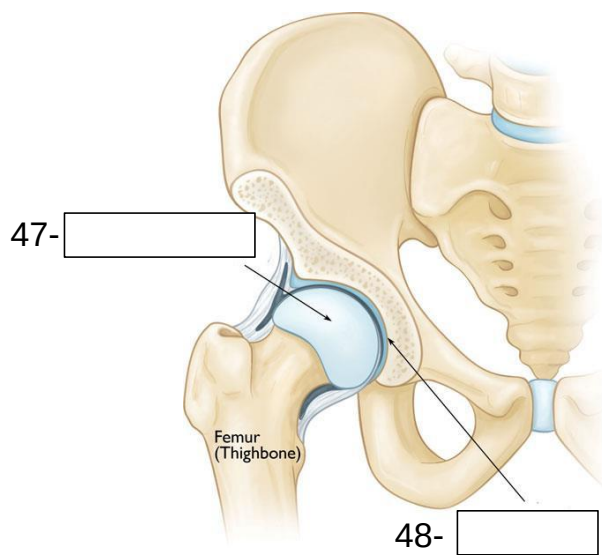

48-



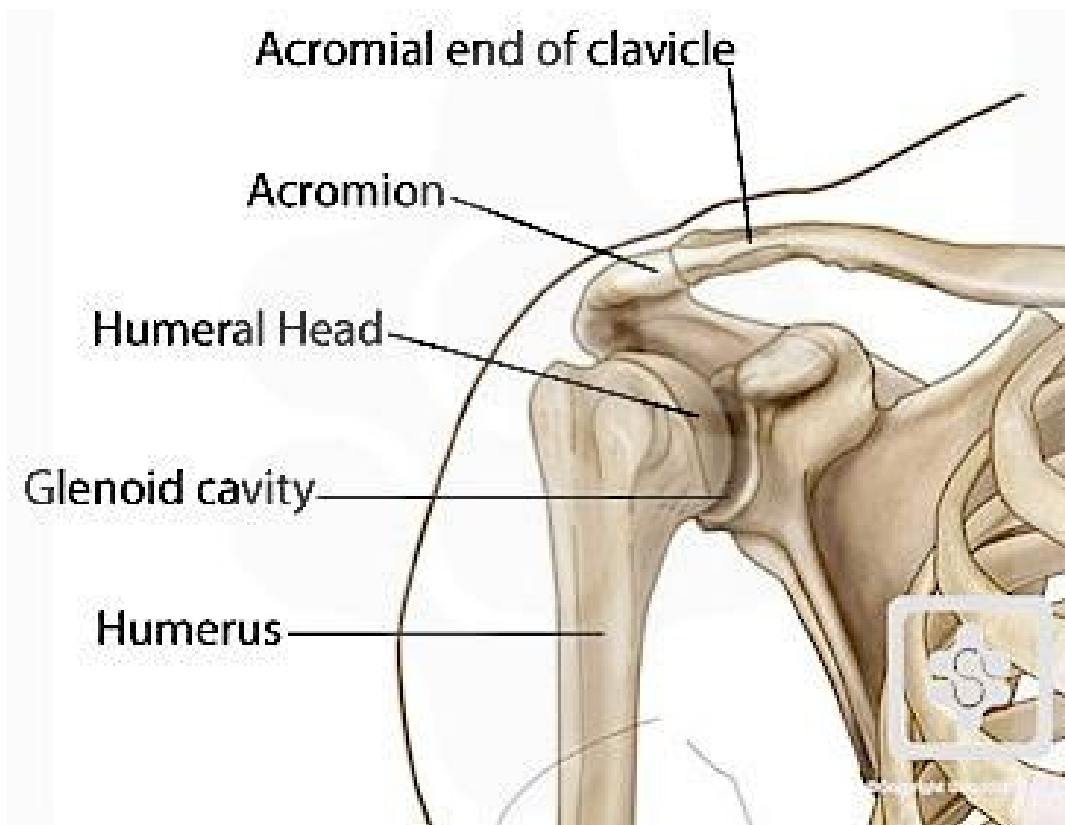

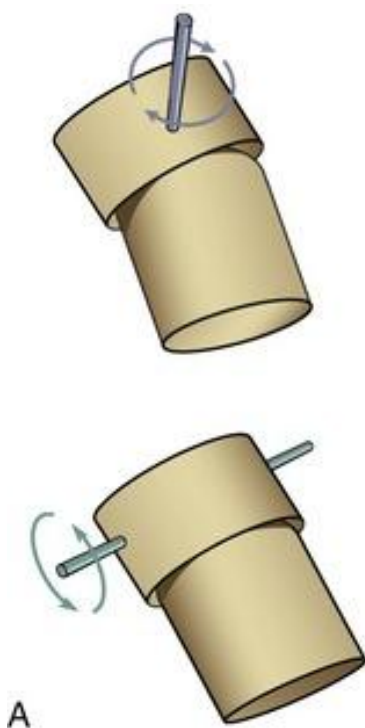

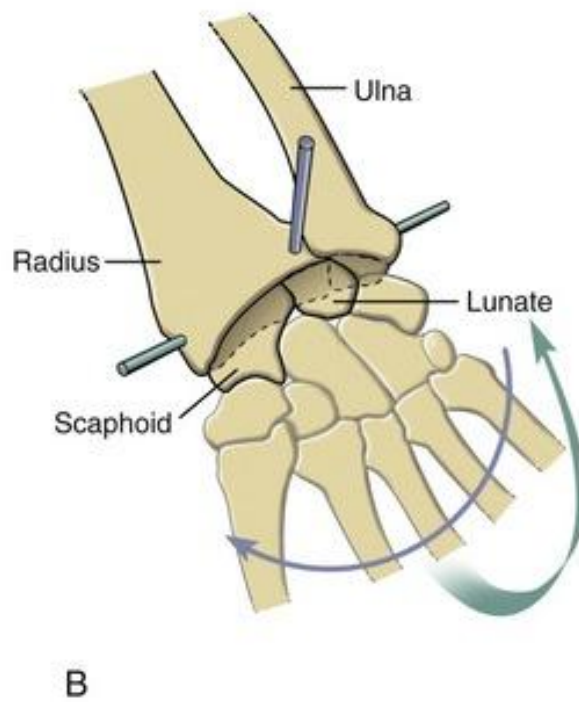

49-



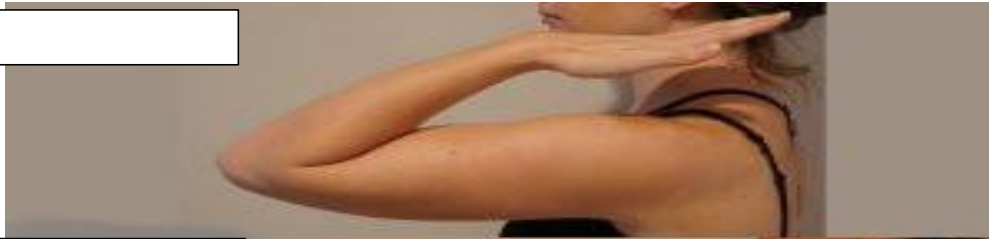

50-



51-



52-

(a)

53-



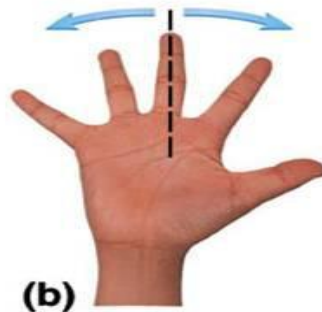

(b)

54-

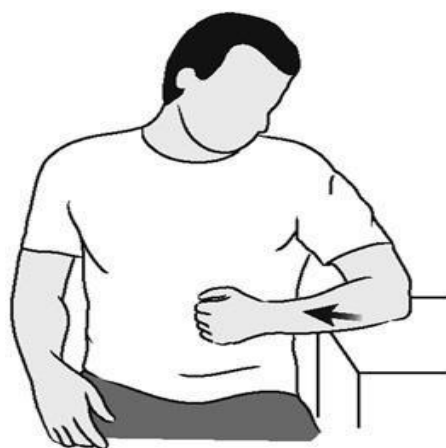

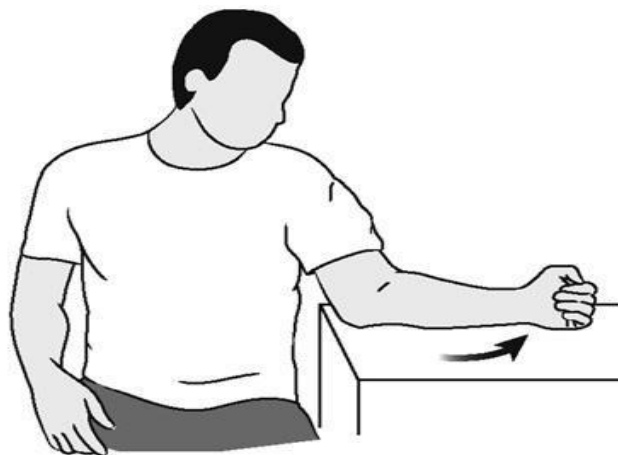

55-

Palm
anterior



Palm
posterior



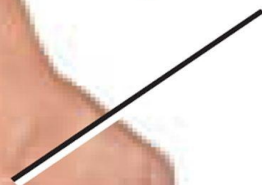

56-

57-

58-

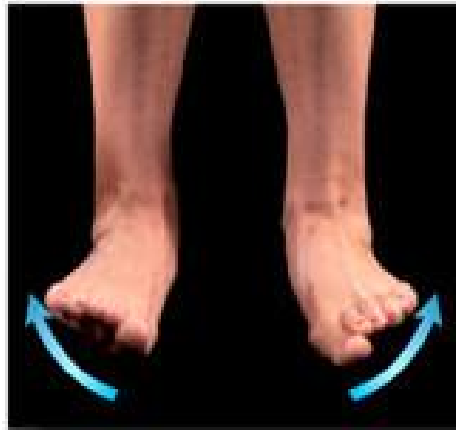

59-

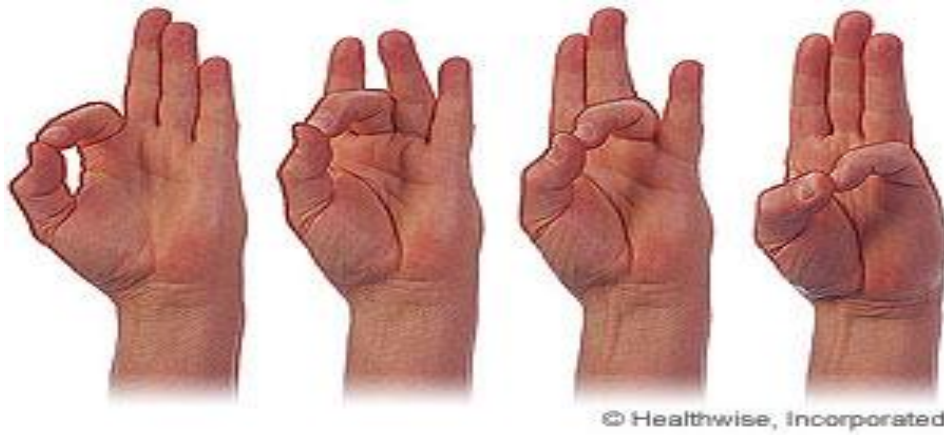

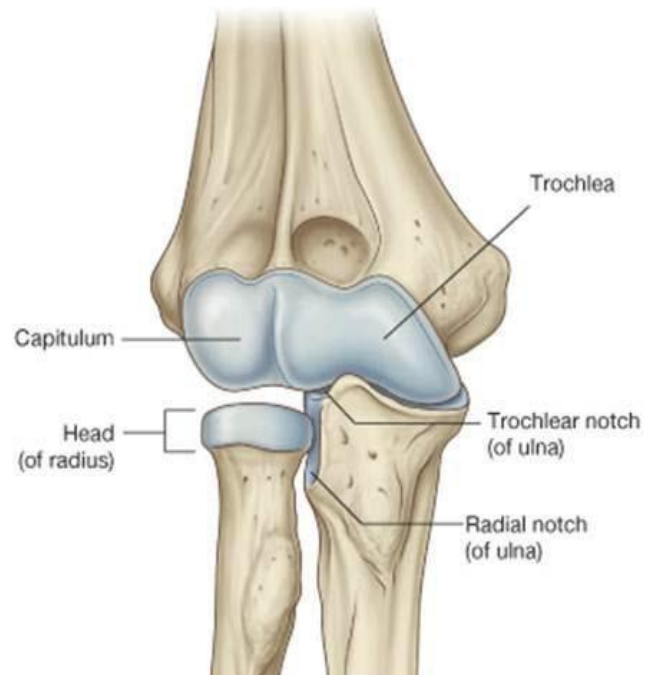

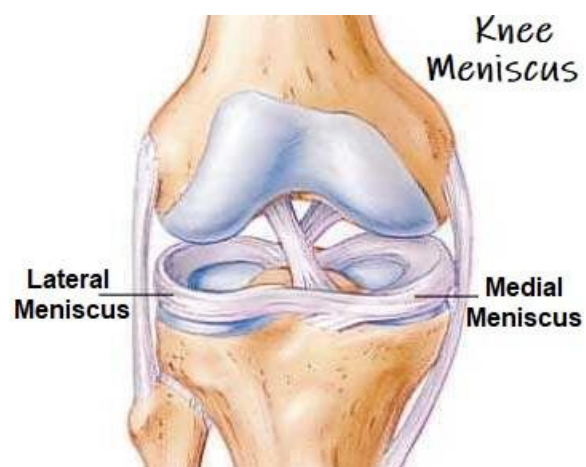

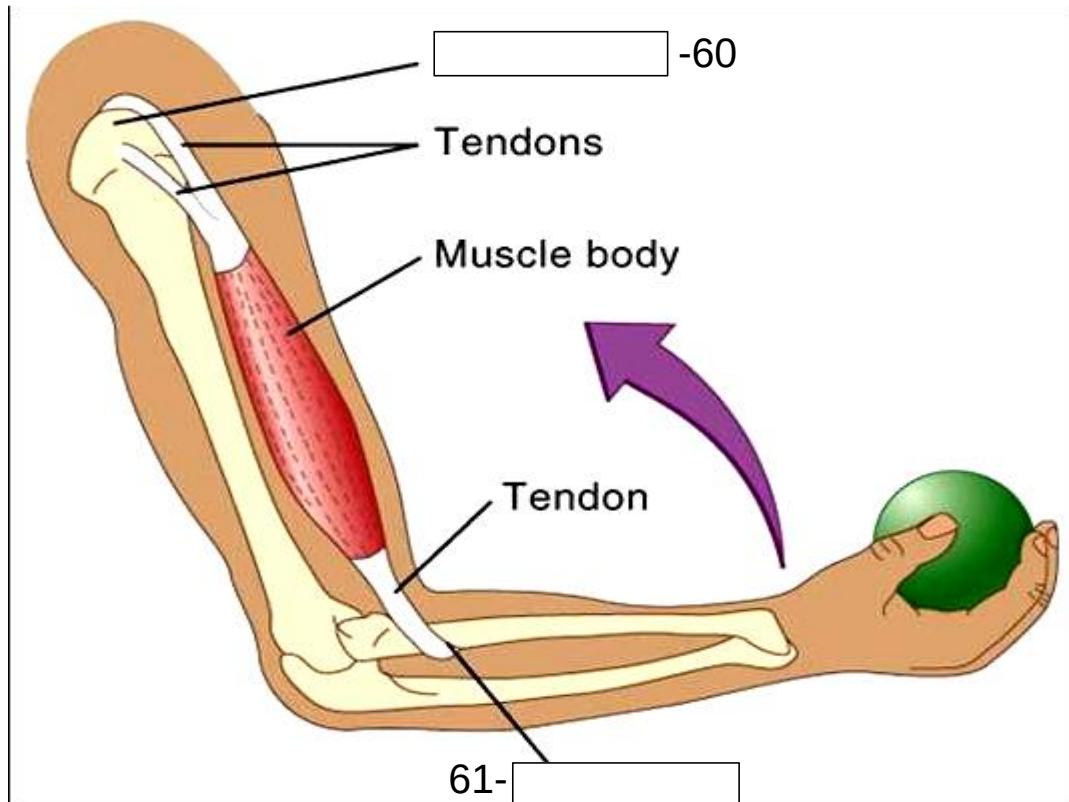

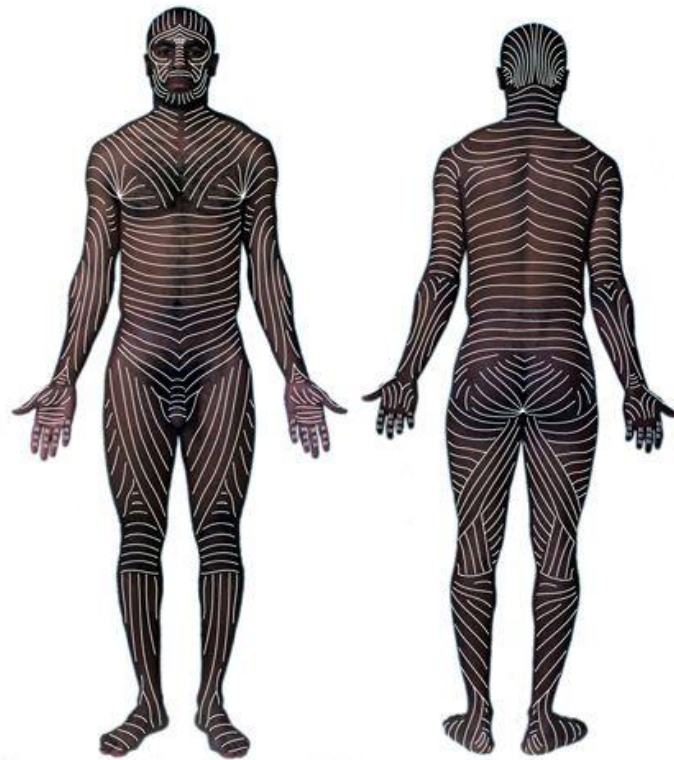

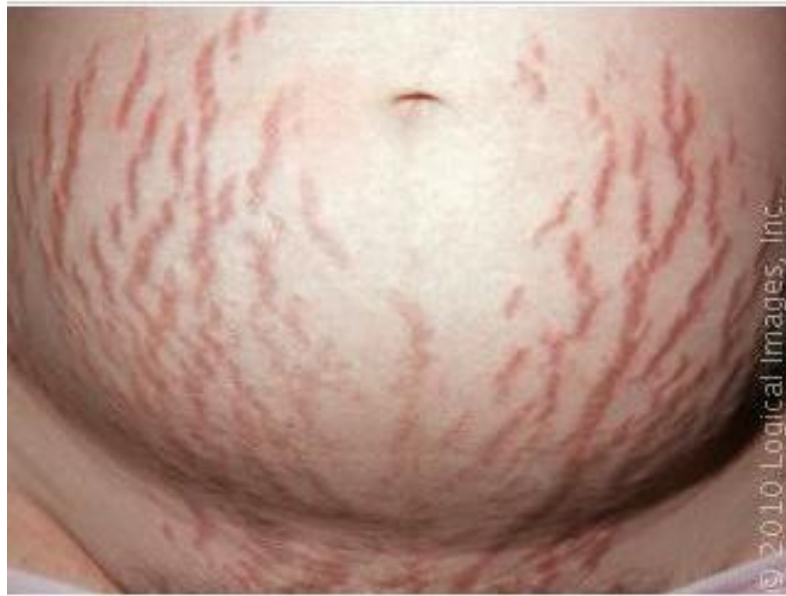

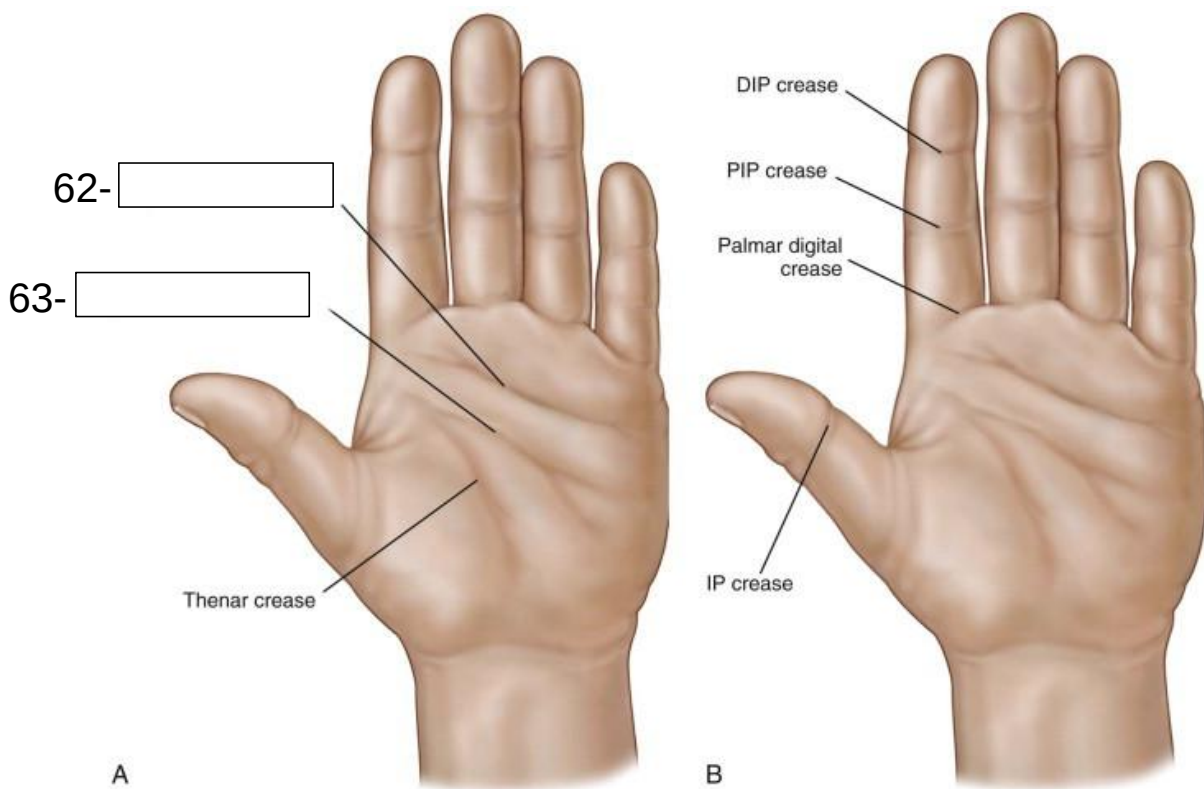

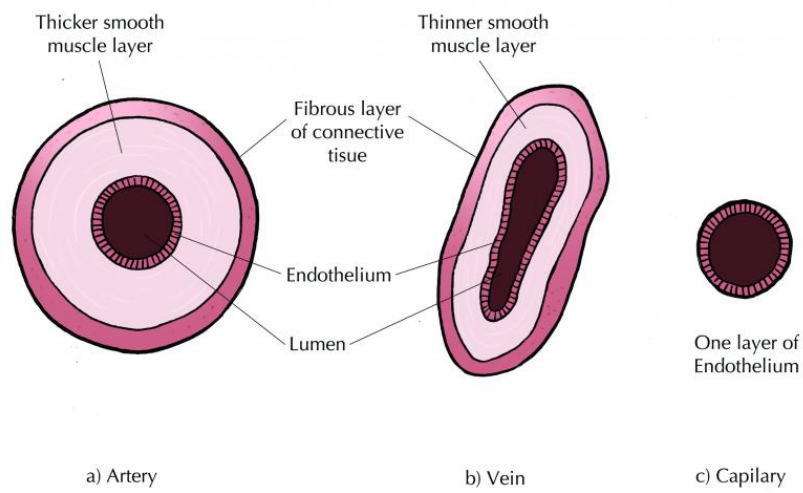

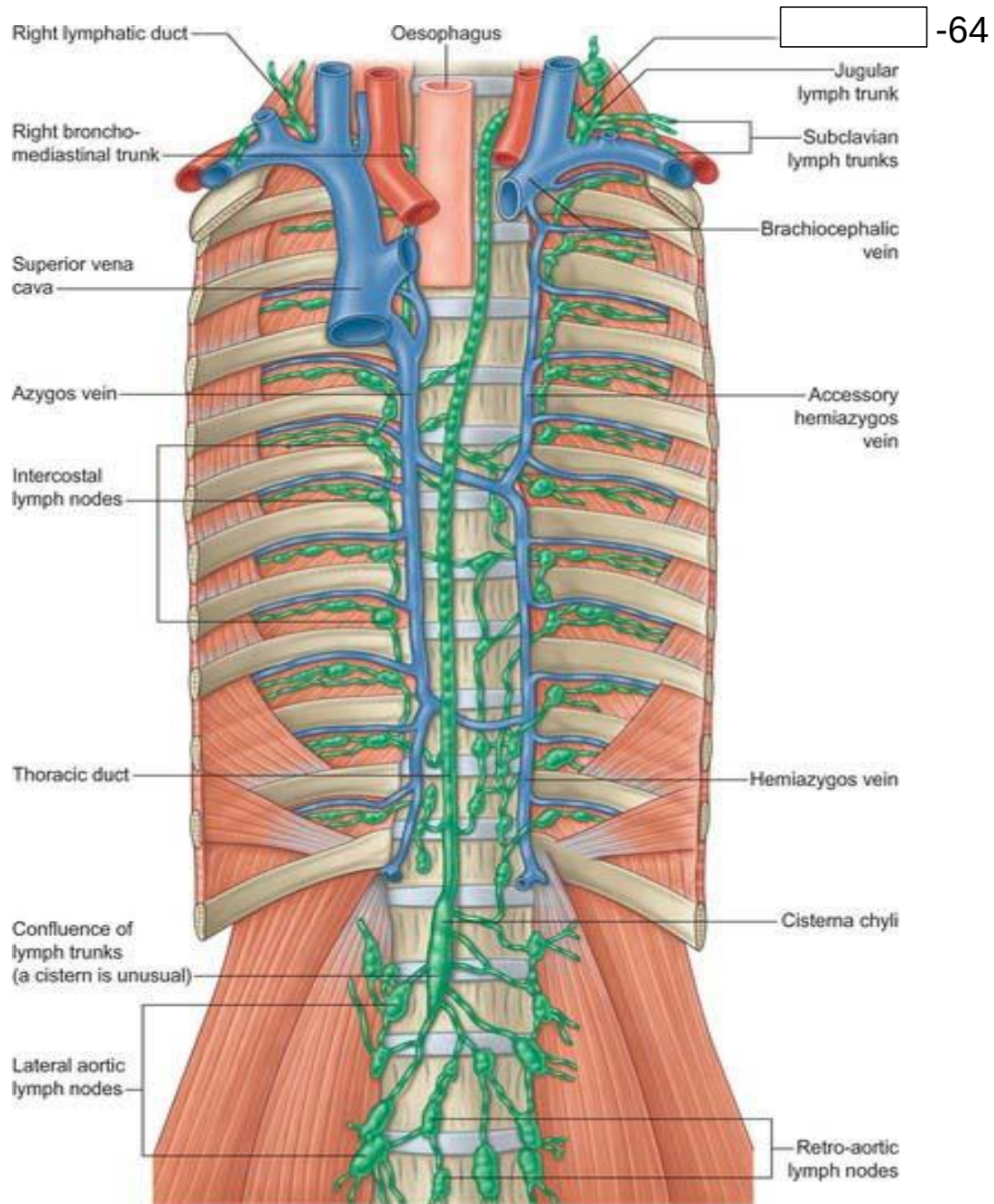

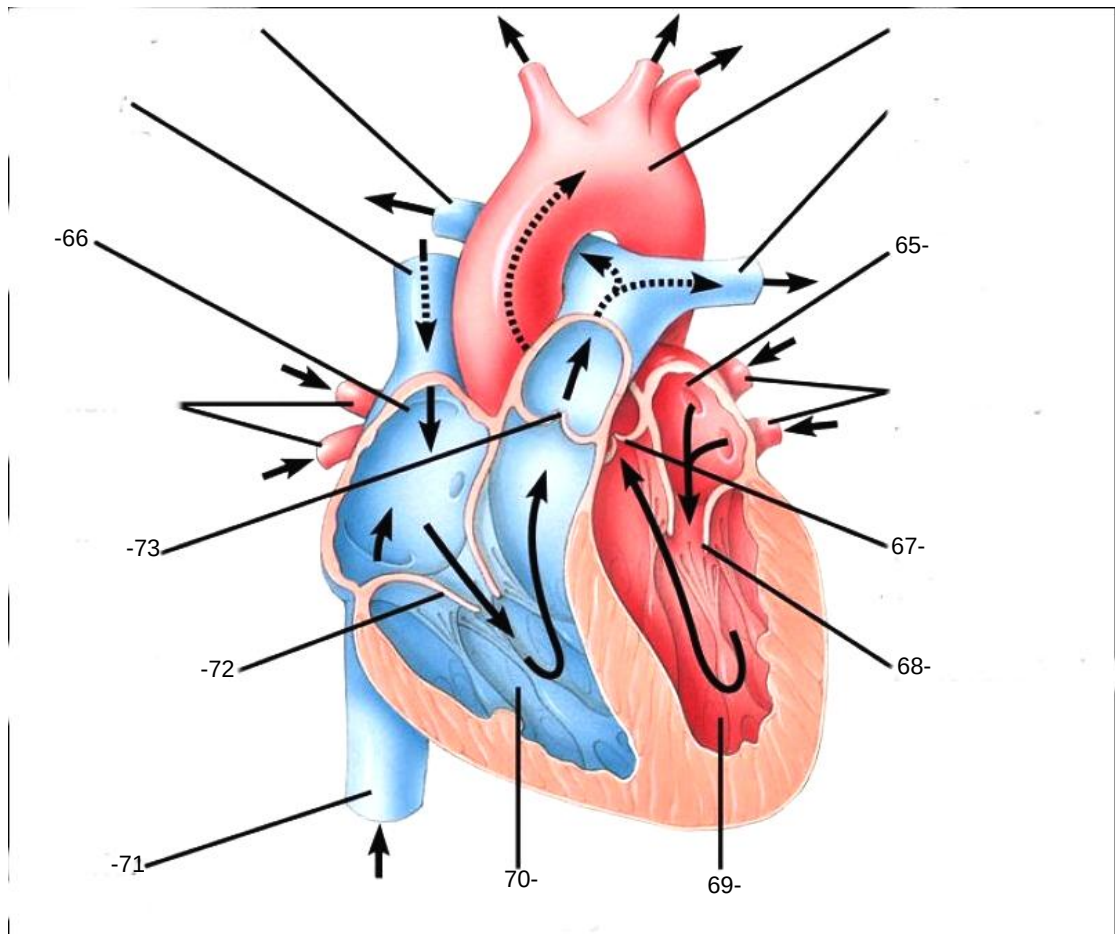

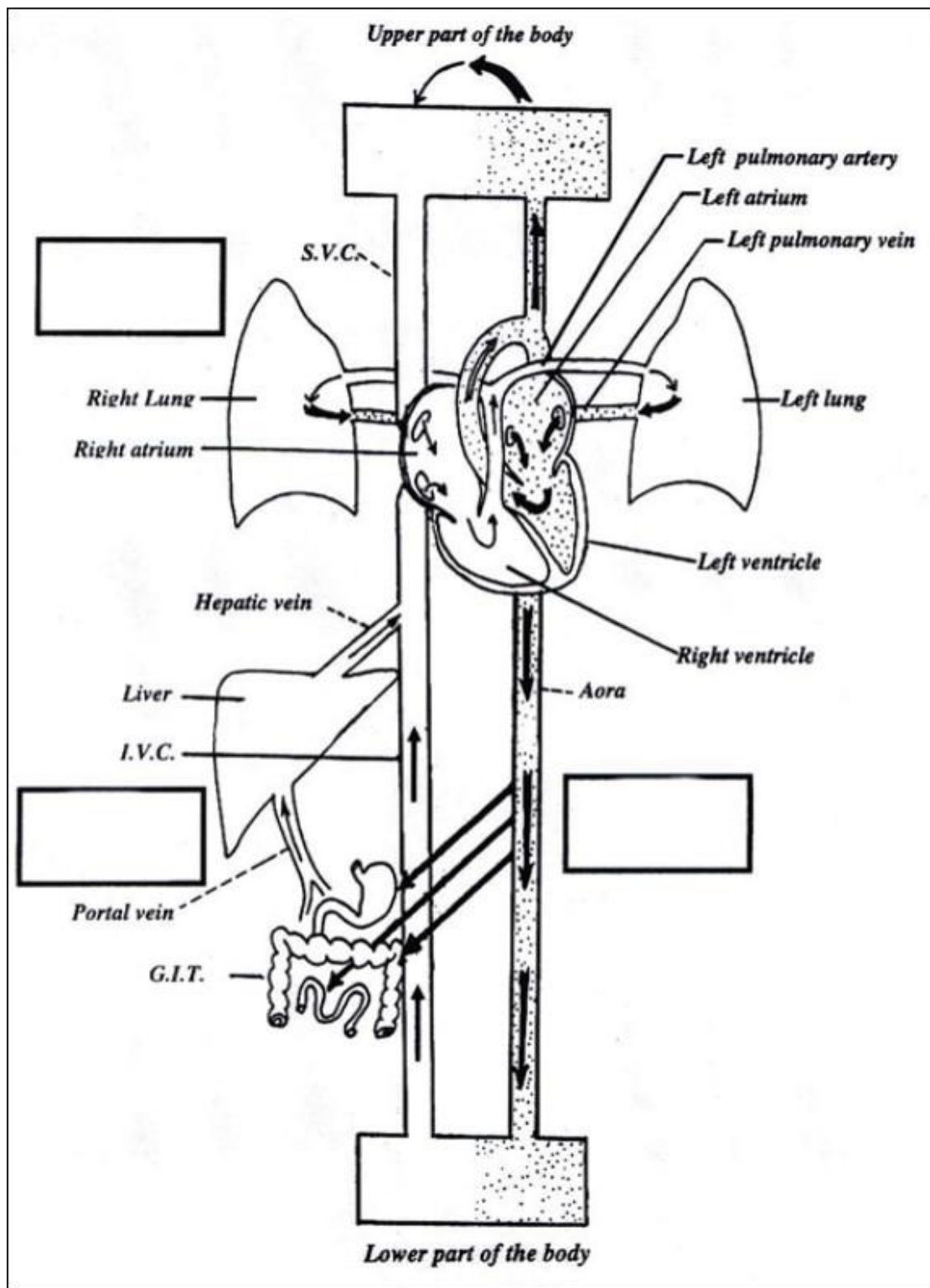

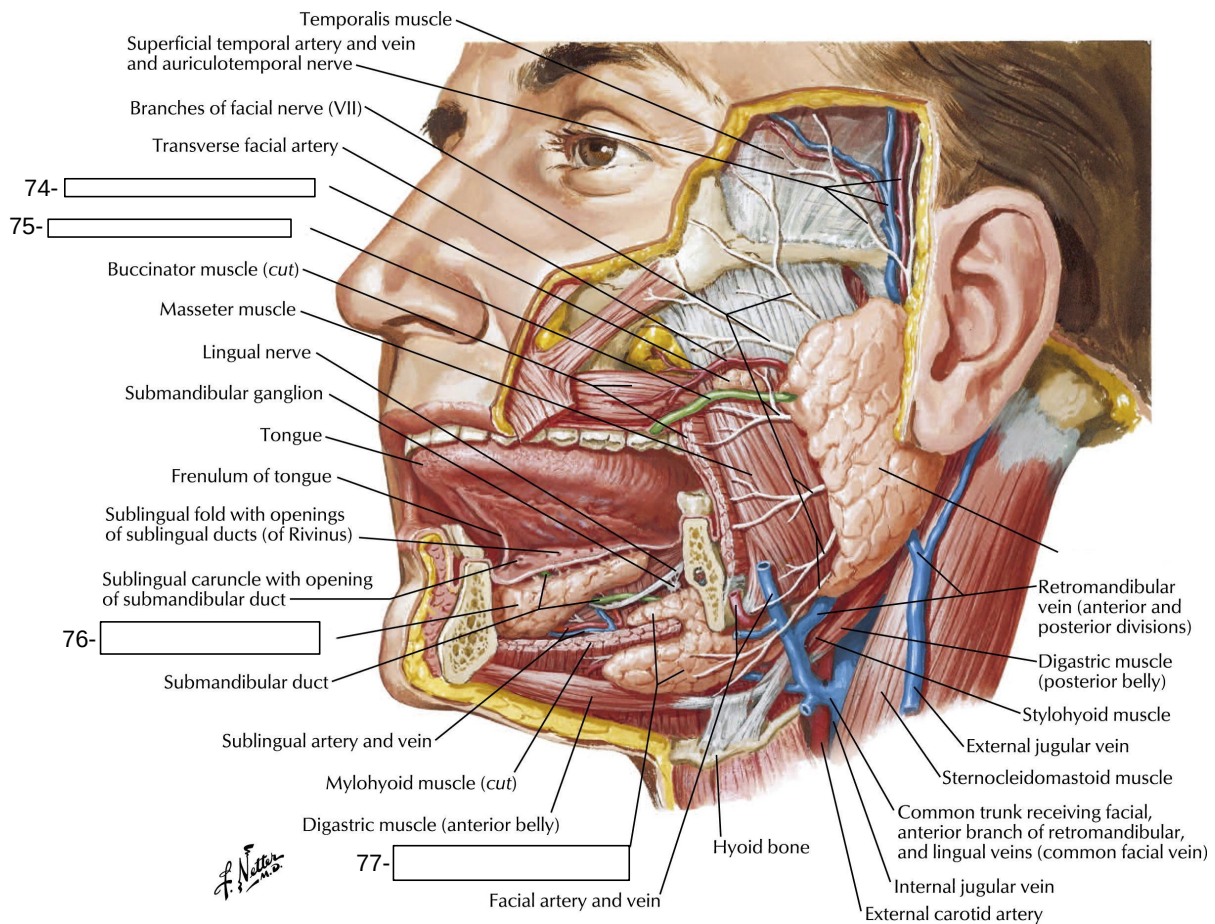

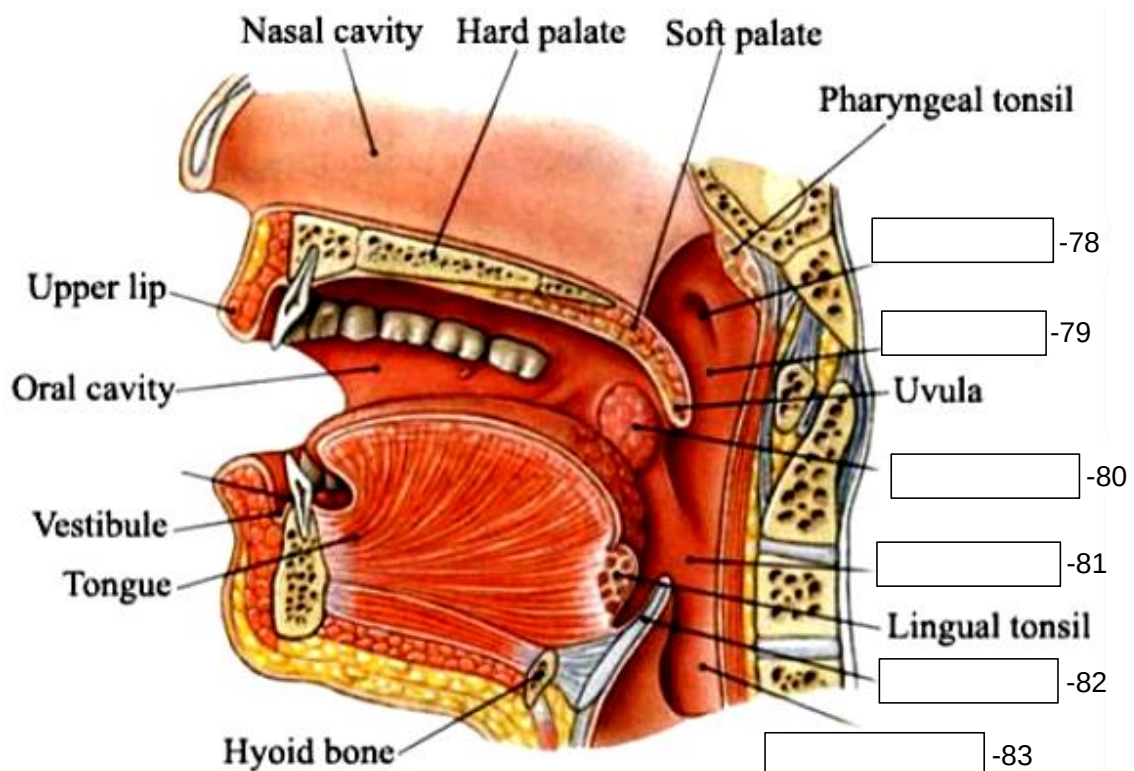

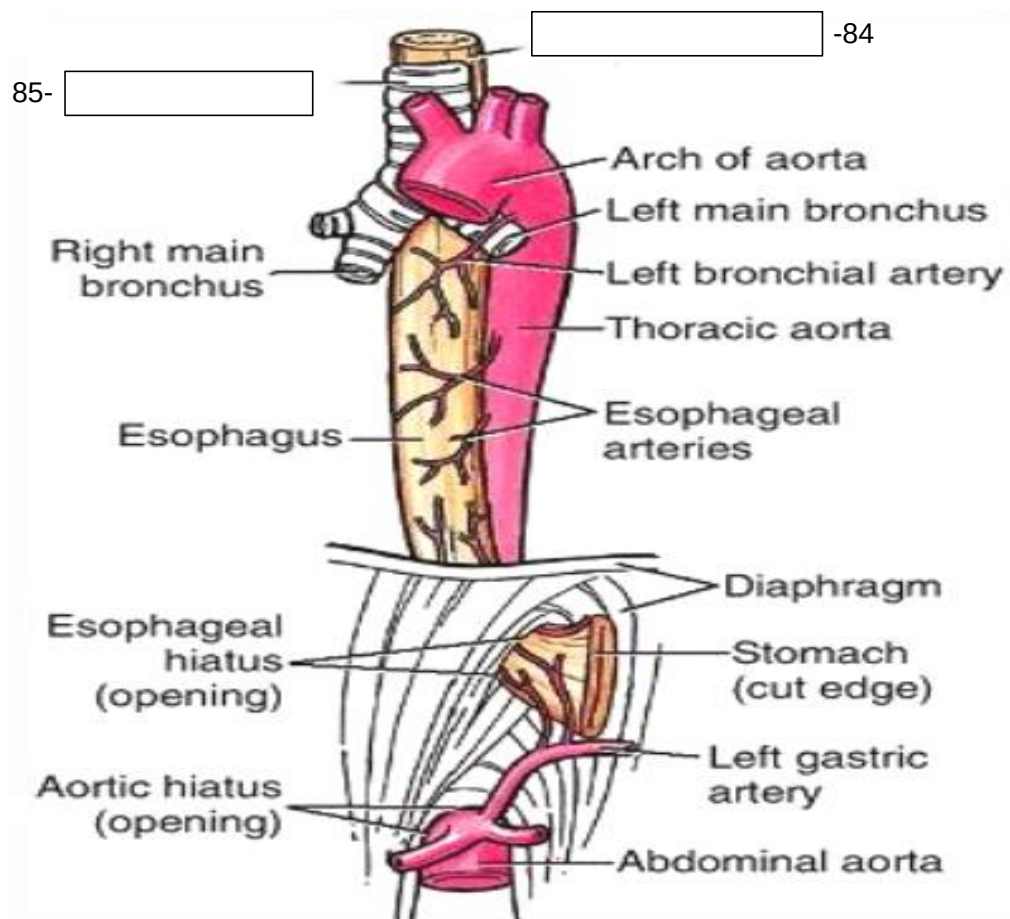

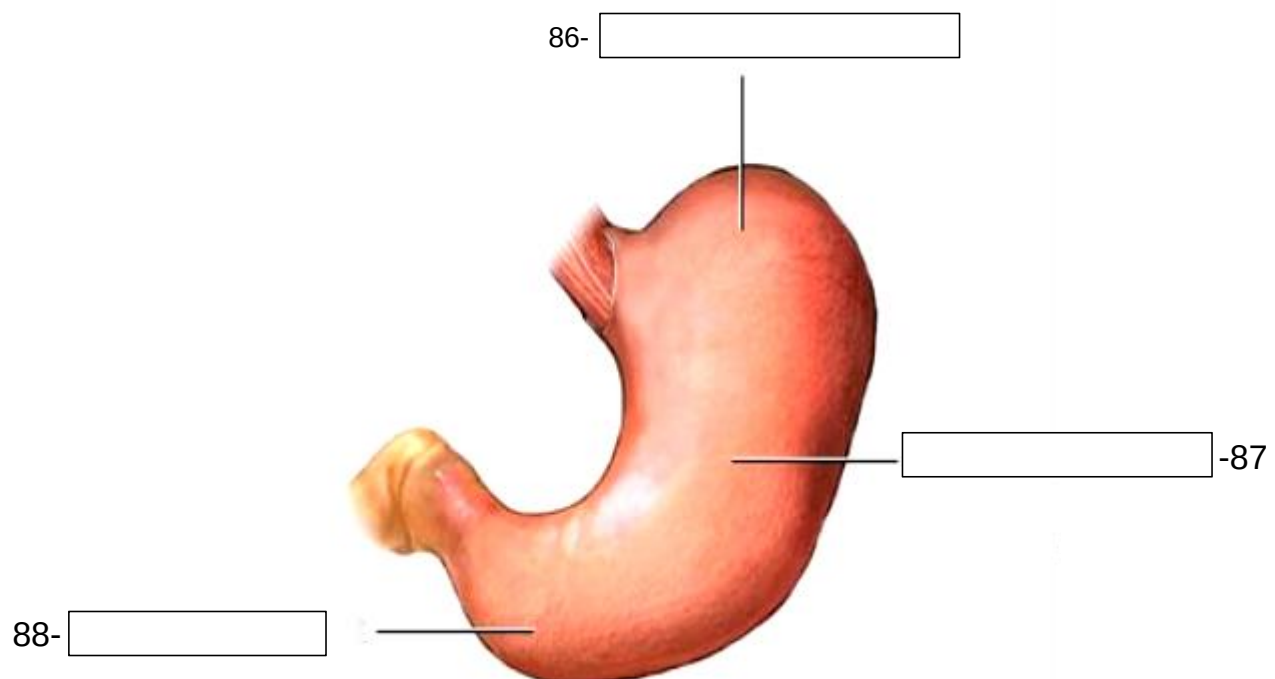

Figure 25.14 Regions of the Small Intestine

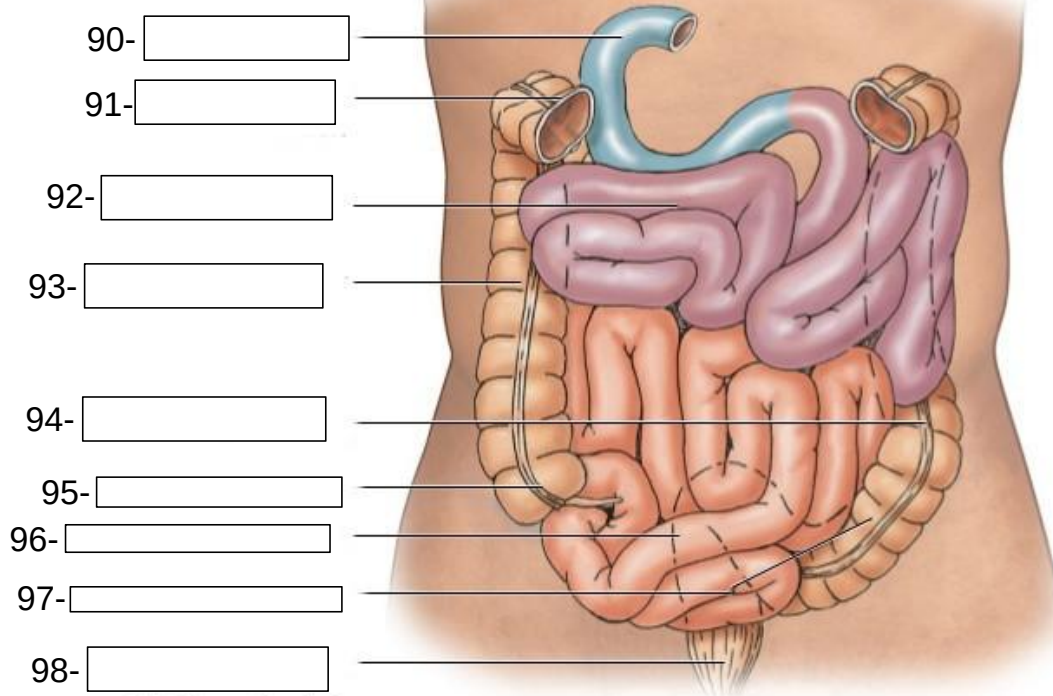

© 2012 Pearson Education, Inc.

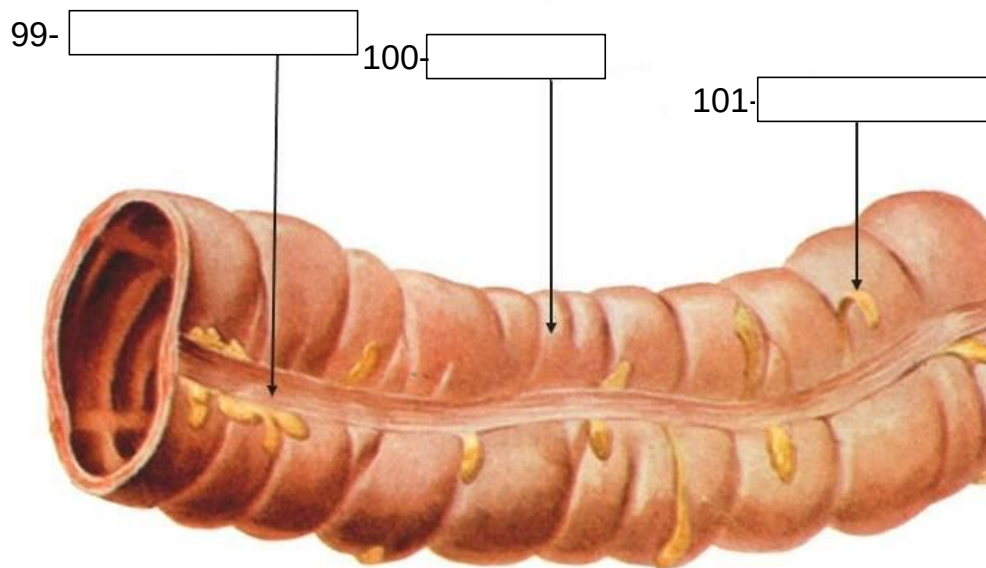

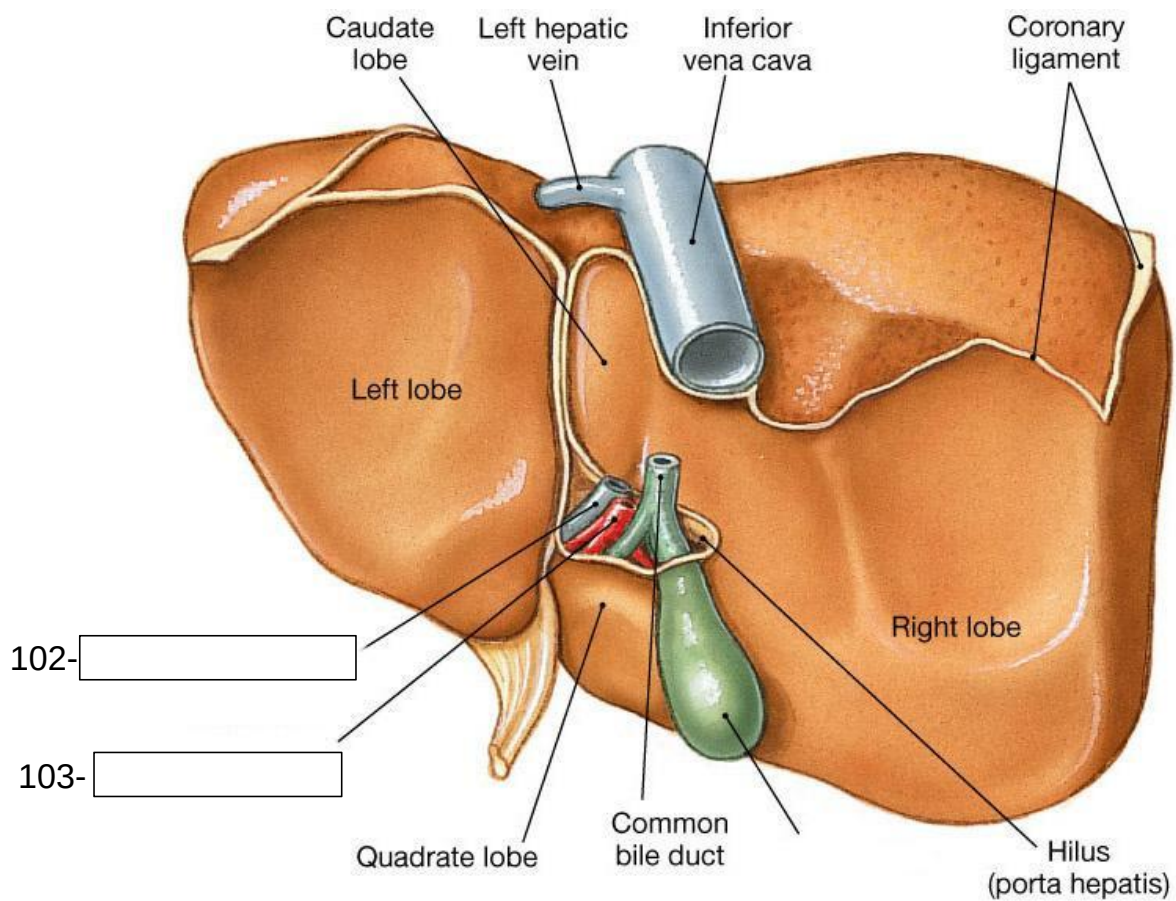

(d) Posterior (visceral) surface

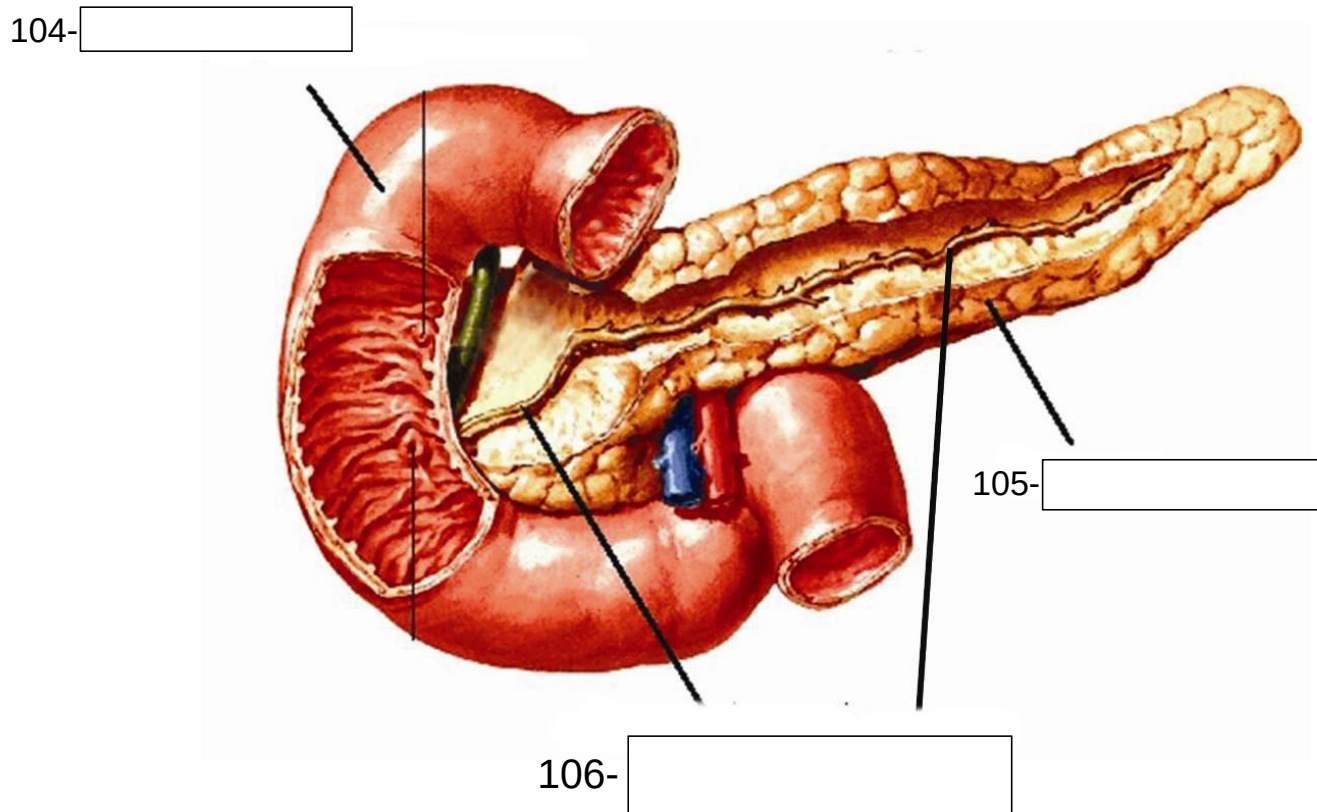

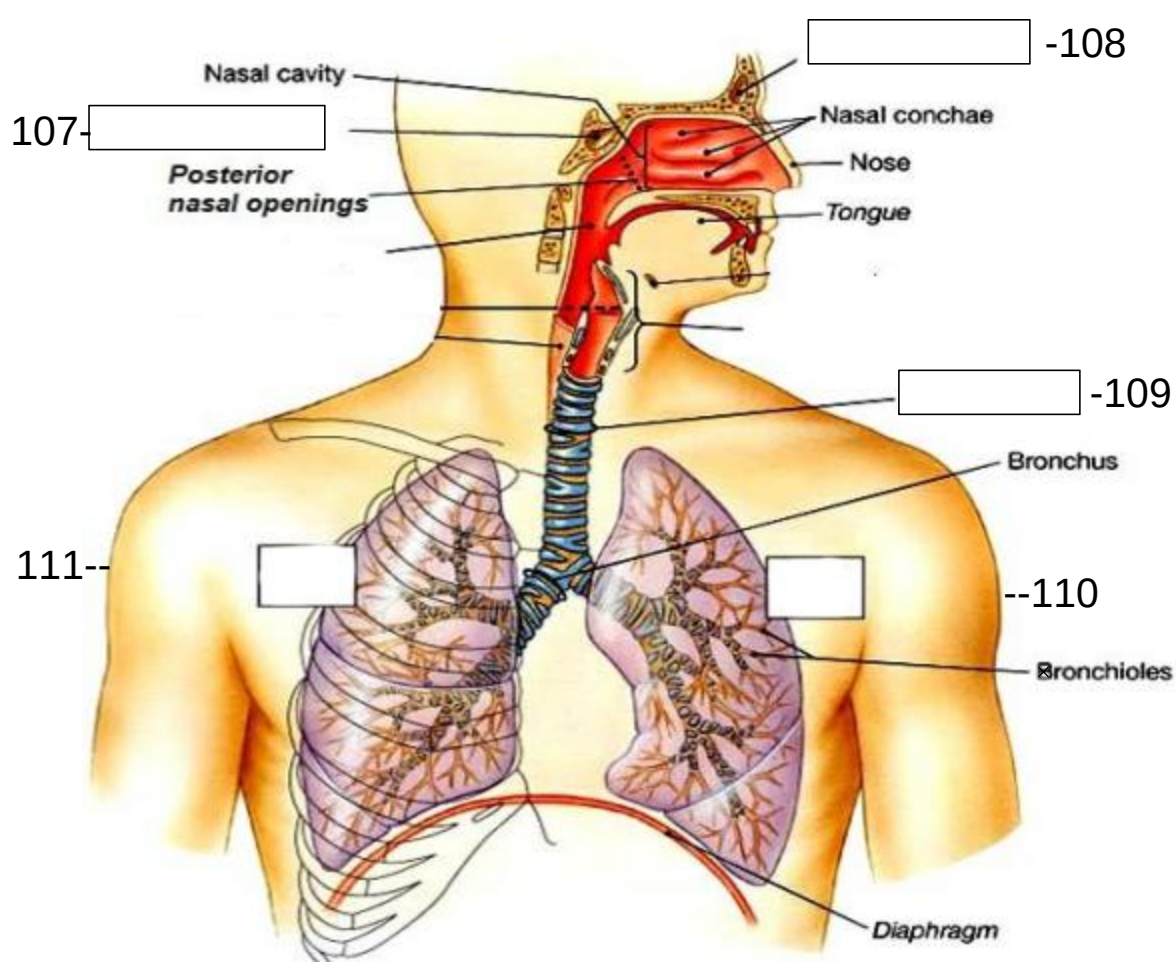

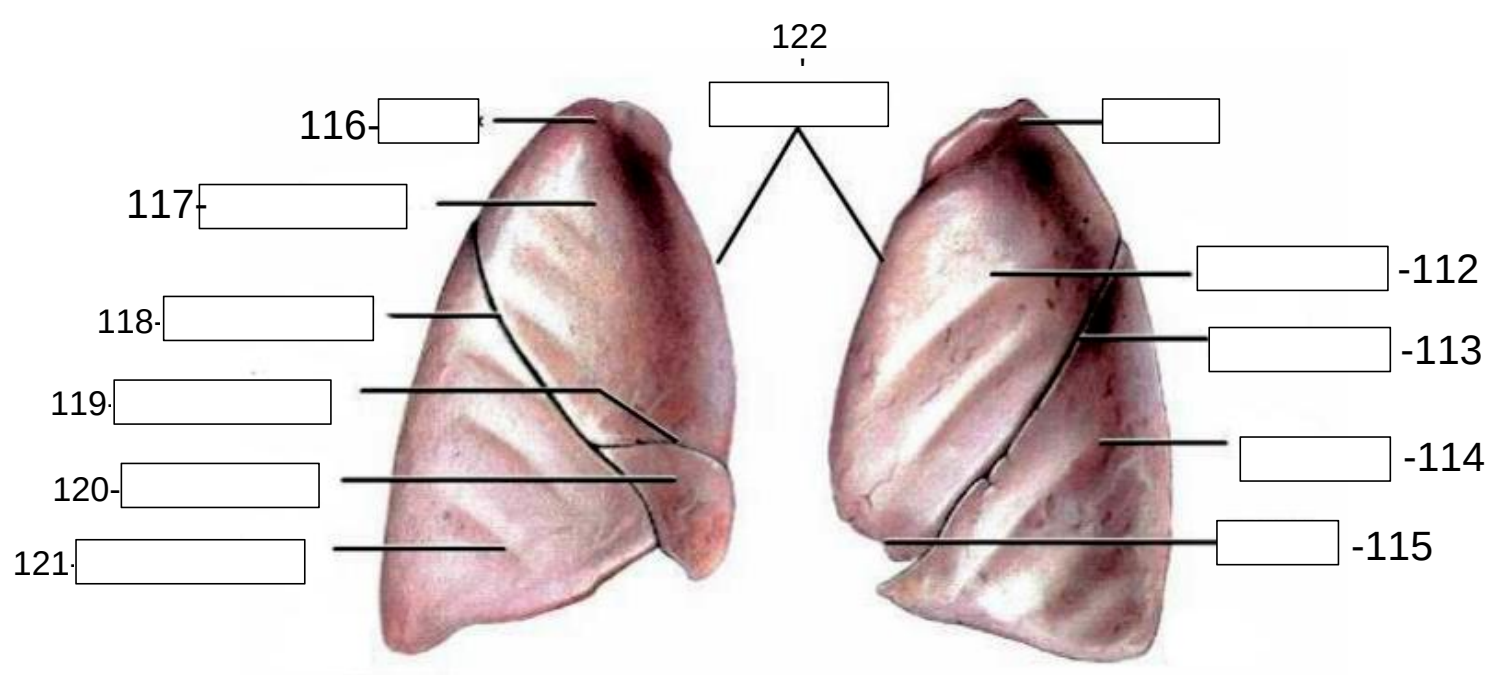

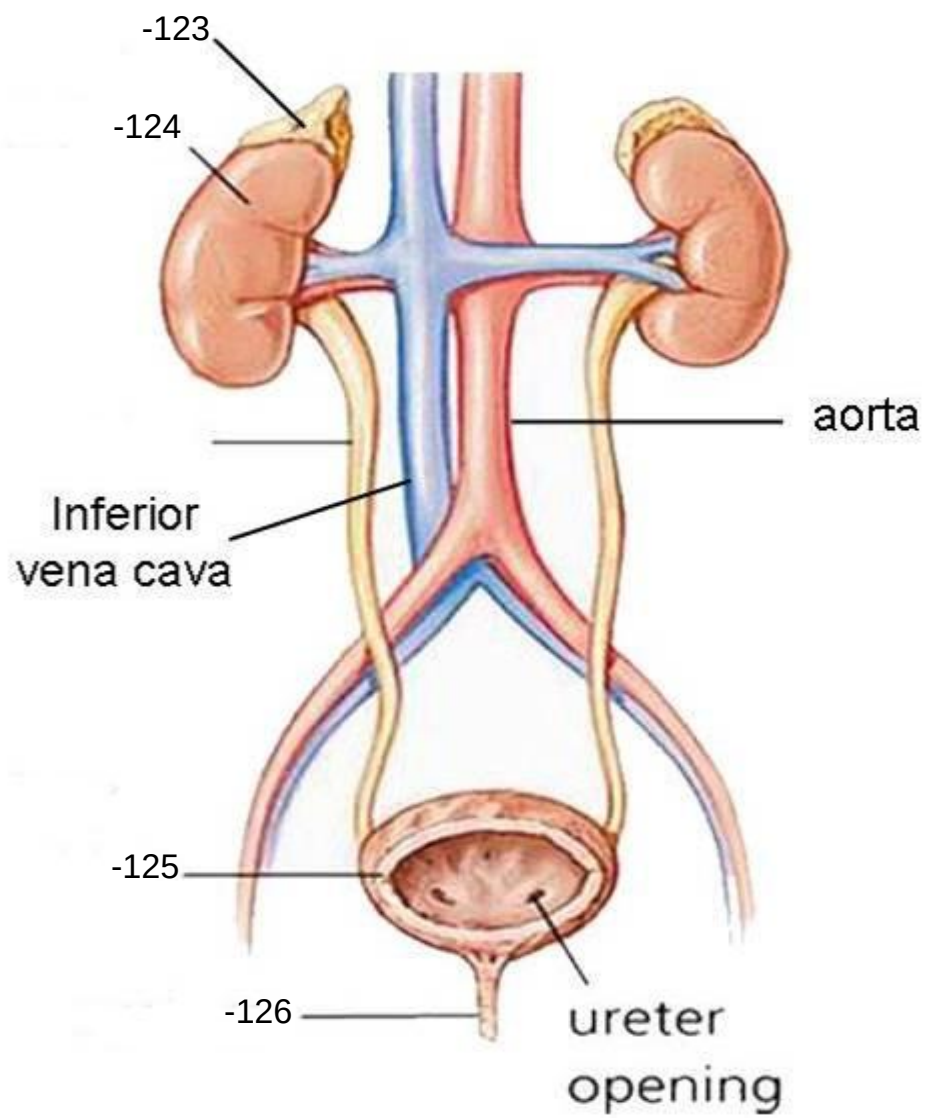

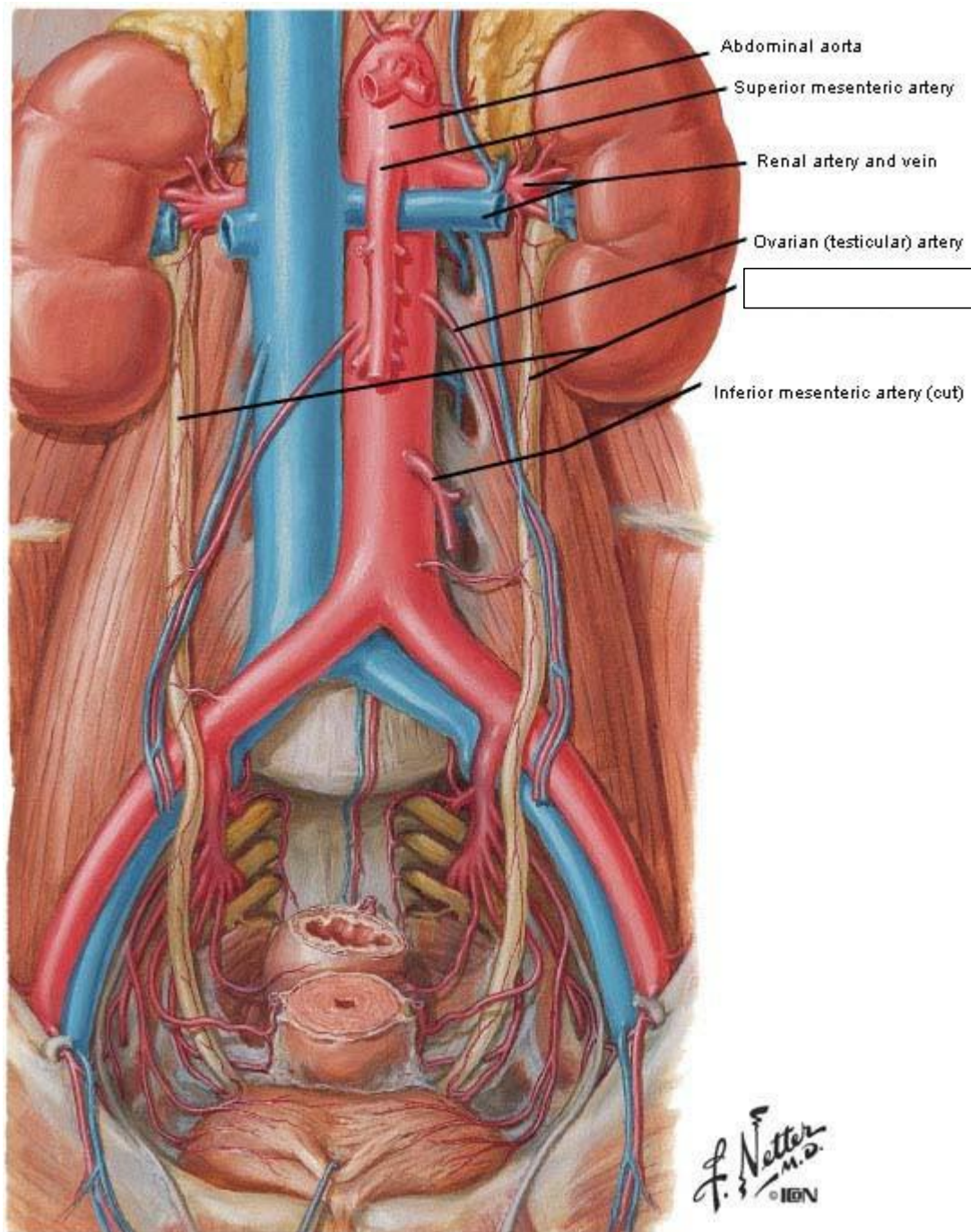

-127



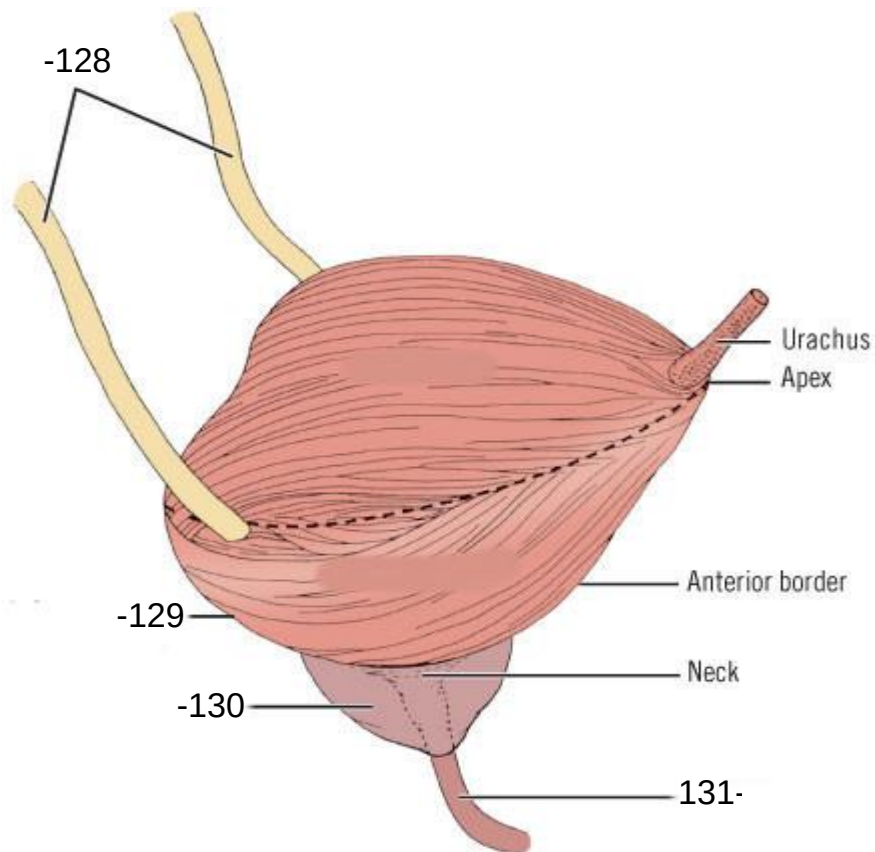

Copyright ©2006 by The McGraw-Hill Companies, Inc.
All rights reserved.



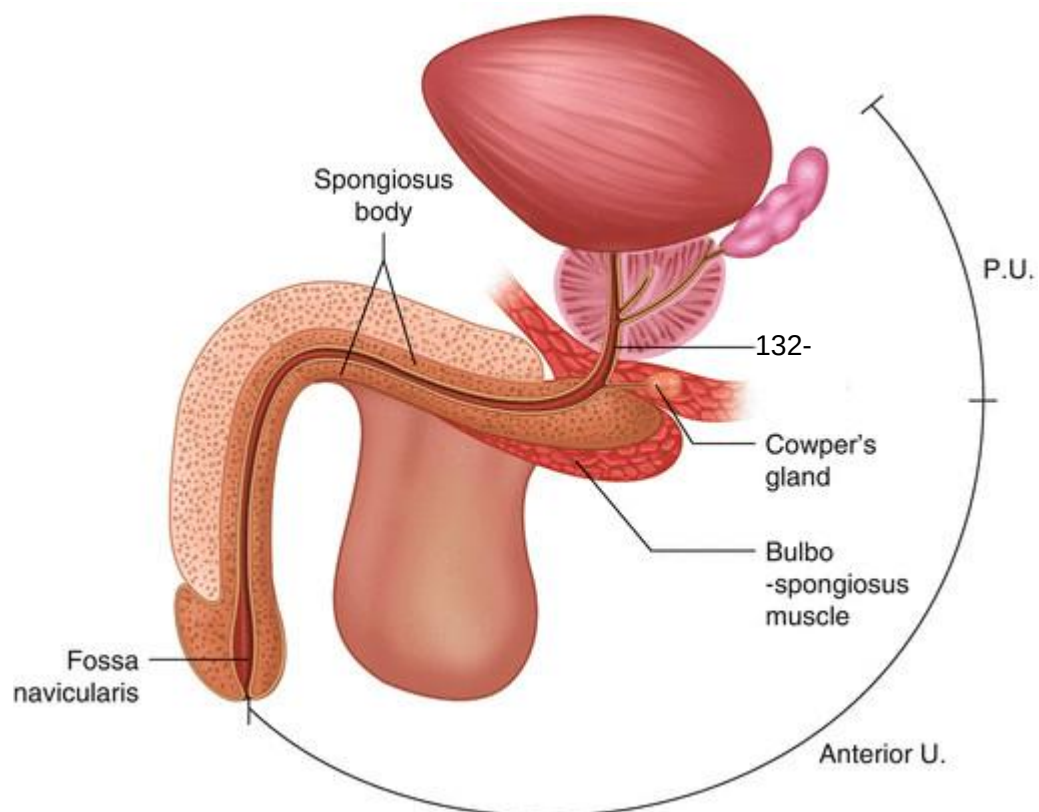

Male Reproductive Tract

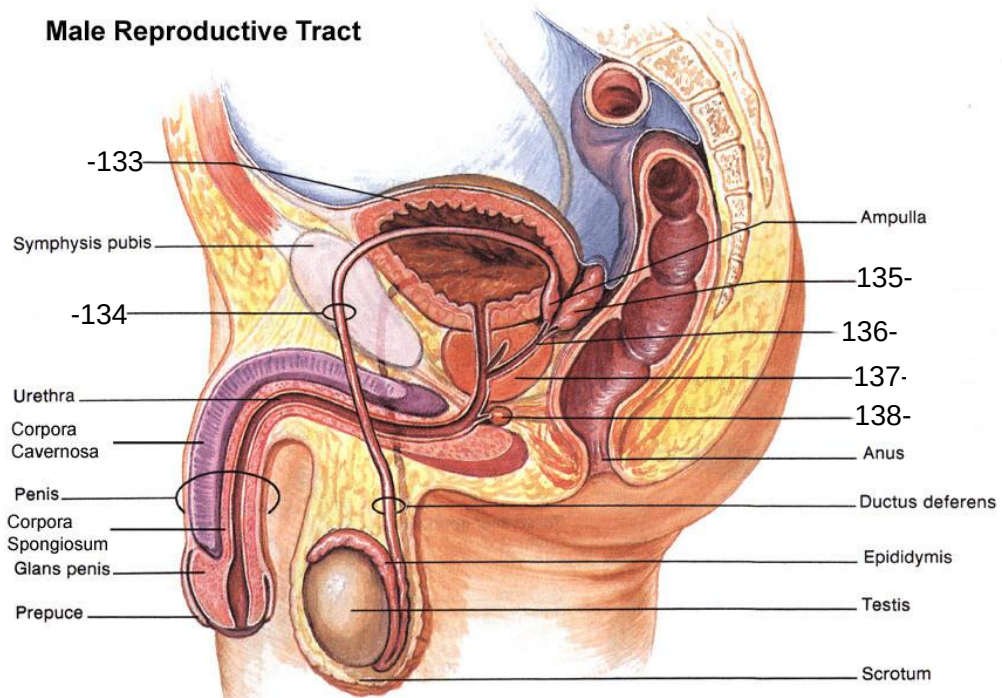

Modified from Van De Graaff, *Human Anatomy*, Wm. C. Brown: Dubuque, IA, 1988.



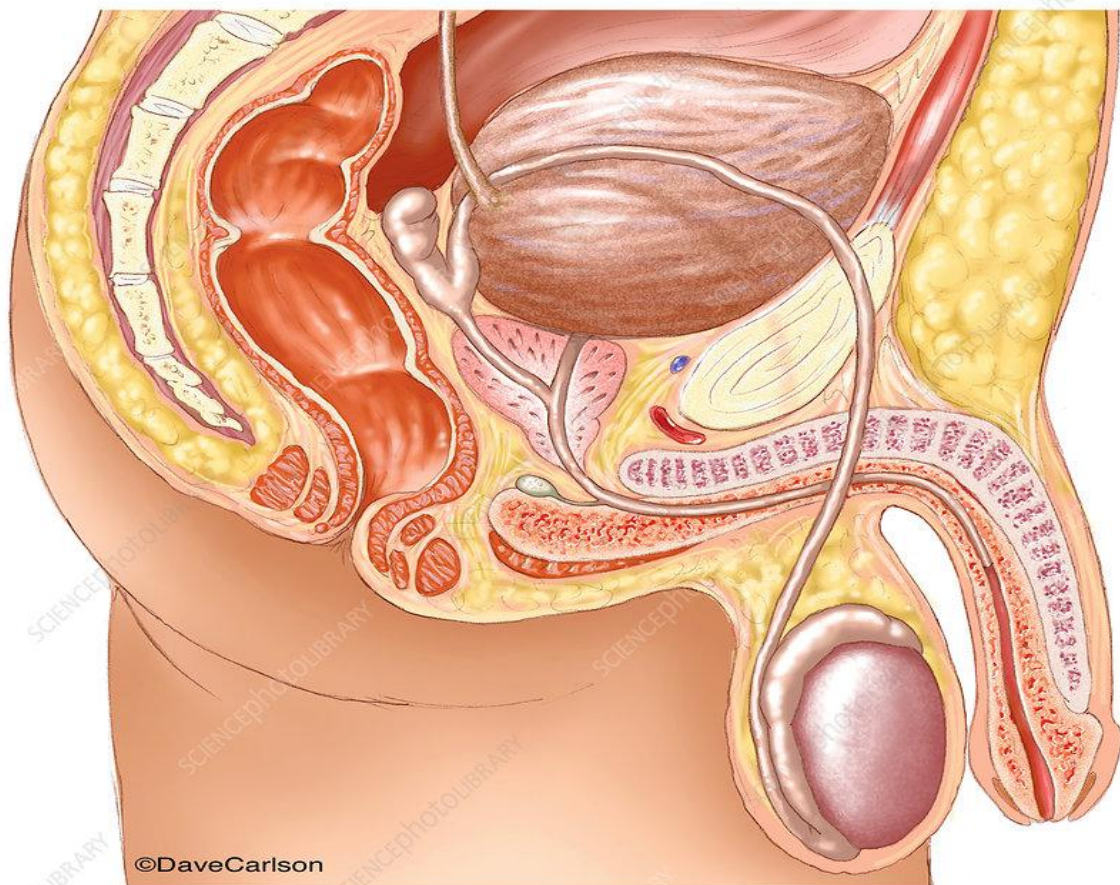

©DaveCarlson







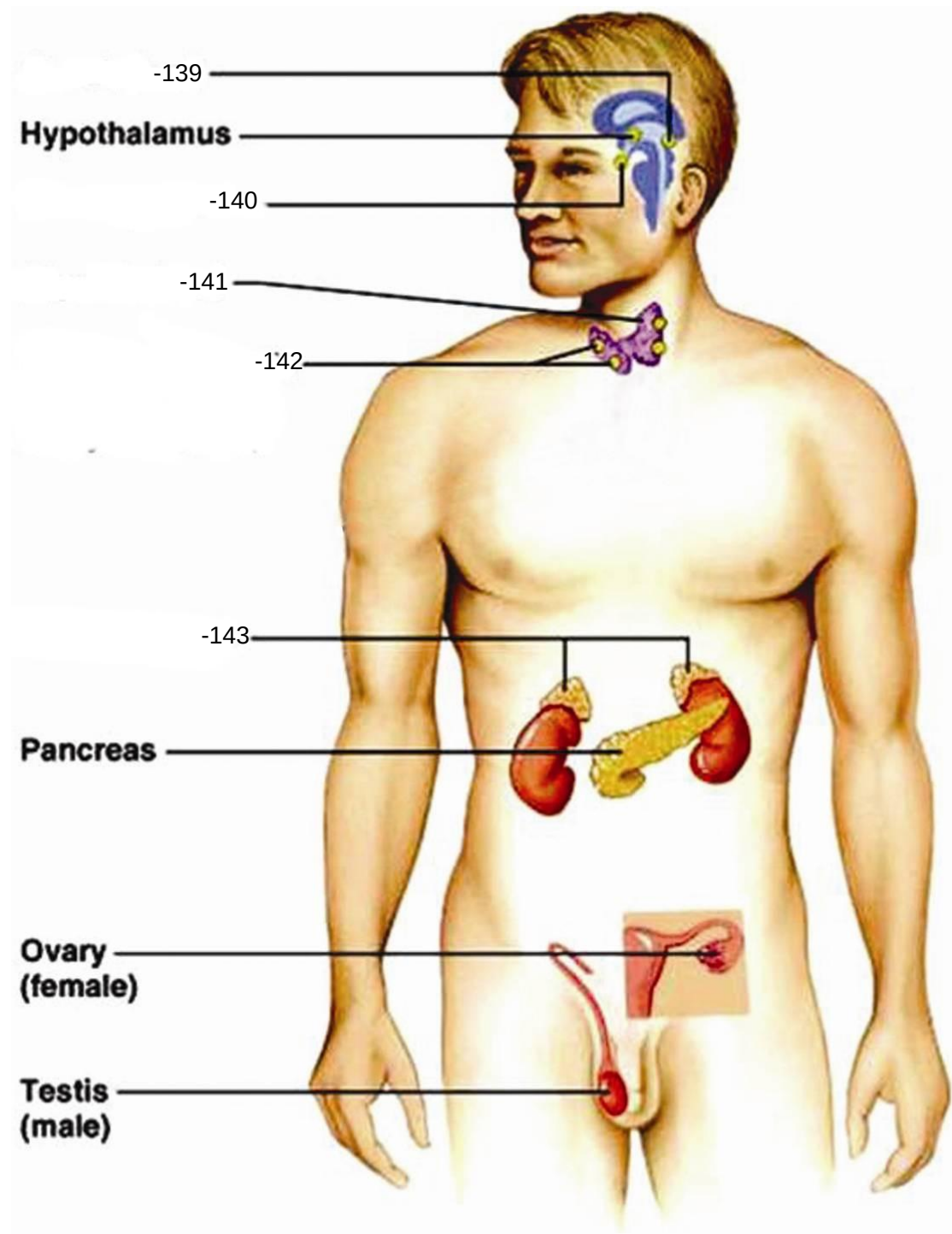

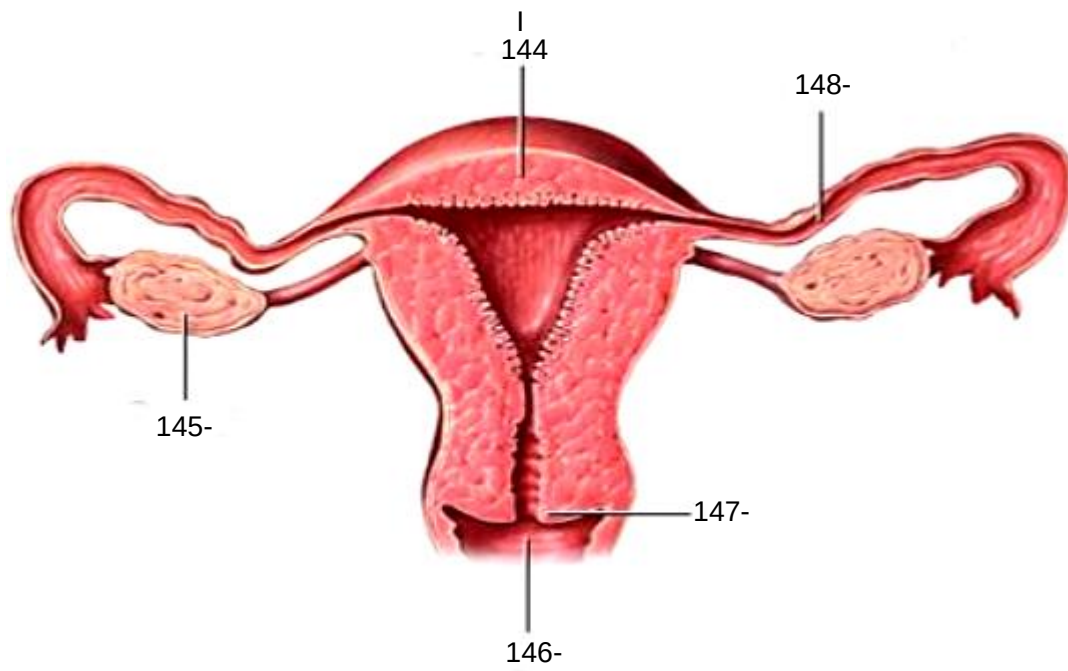

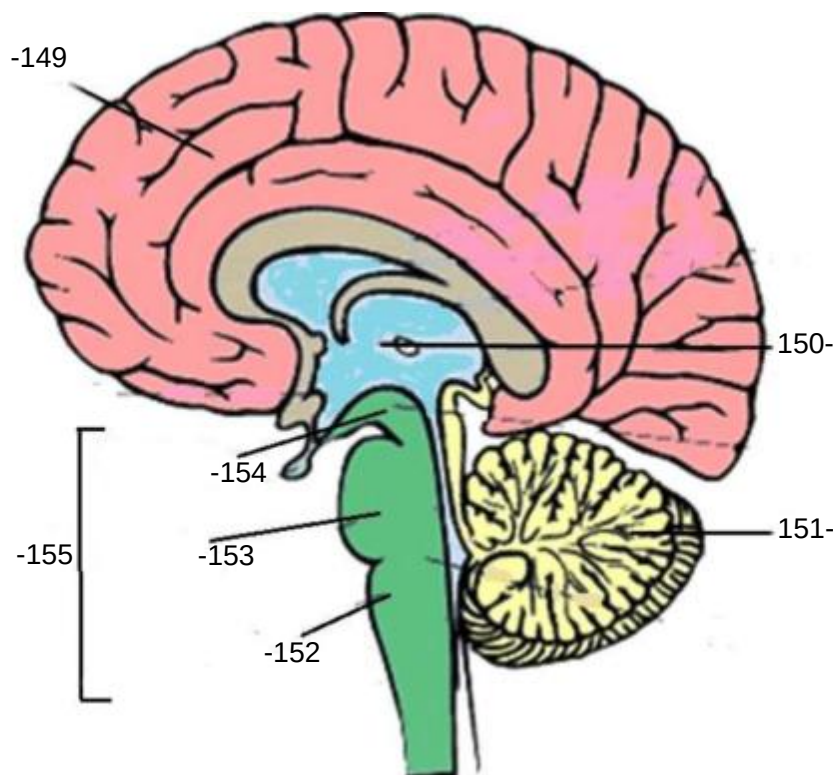

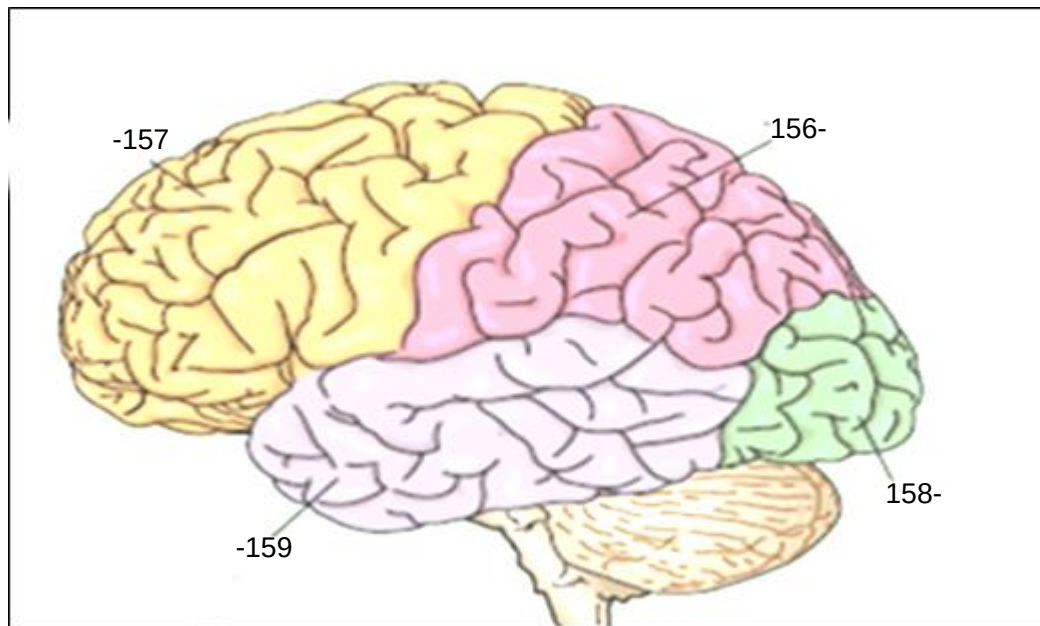

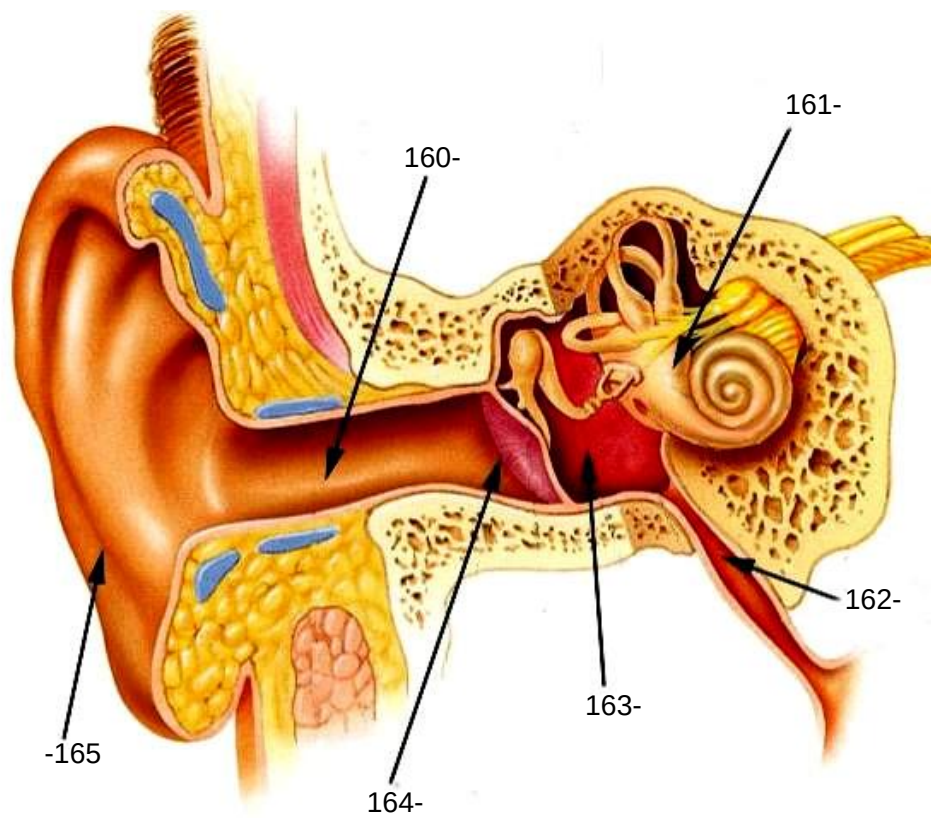

External Eye Anatomy

